Interactive CardioVascular and Thoracic Surgery (2014) 1-10 doi:10.1093/icvts/ivu397

**STATE OF THE ART - THORACIC** 

# Surgical management for the first 48 h following blunt chest trauma: state of the art (excluding vascular injuries)

Henri de Lesquen<sup>a,\*</sup>, Jean-Philippe Avaro<sup>a</sup>, Lucile Gust<sup>b</sup>, Robert Michael Ford<sup>c</sup>, Fabien Beranger<sup>a</sup>, Claudia Natale<sup>a</sup>, Pierre-Mathieu Bonnet<sup>a</sup> and Xavier-Benoît D'Journo<sup>b</sup>

<sup>a</sup> Department of Thoracic and Vascular Surgery, Sainte Anne Military Teaching Hospital, Toulon, France

<sup>b</sup> Department of Thoracic Surgery and Diseases of the Esophagus, Aix-Marseille University, Assistance Publique-Hôpitaux de Marseille, Hôpital Nord, Marseille, France

<sup>c</sup> Faculty of Medicine and Health, University of Leeds, Leeds, UK

\* Corresponding author. Department of Thoracic and Vascular Surgery, Sainte Anne Military Teaching Hospital, Toulon, France; Mailing: Service de Chirurgie Thoracique, HIA Sainte Anne, 2 boulevard Sainte Anne 83800 TOULON Cedex 9. France. Tel: +33-6-99086470; fax: +33-4-91617178; e-mail: henridelesquen@gmail.com (H. de Lesquen).

Received 27 August 2014; received in revised form 30 October 2014; accepted 3 November 2014

#### Abstract

This review aims to answer the most common questions in routine surgical practice during the first 48 h of blunt chest trauma (BCT) management. Two authors identified relevant manuscripts published since January 1994 to January 2014. Using preferred reporting items for systematic reviews and meta-analyses statement, they focused on the surgical management of BCT, excluded both child and vascular injuries and selected 80 studies. Tension pneumothorax should be promptly diagnosed and treated by needle decompression closely followed with chest tube insertion (Grade D). All traumatic pneumothoraces are considered for chest tube insertion. However, observation is possible for selected patients with small unilateral pneumothoraces without respiratory disease or need for positive pressure ventilation (Grade C). Symptomatic traumatic haemothoraces or haemothoraces >500 ml should be treated by chest tube insertion (Grade D). Occult pneumothoraces and occult haemothoraces are managed by observation with daily chest X-rays (Grades B and C). Periprocedural antibiotics are used to prevent chest-tube-related infectious complications (Grade B). No sign of life at the initial assessment and cardiopulmonary resuscitation duration >10 min are considered as contraindications of Emergency Department Thoracotomy (Grade C). Damage Control Thoracotomy is performed for either massive air leakage or refractive shock or ongoing bleeding enhanced by chest tube output >1500 ml initially or >200 ml/h for 3 h (Grade D). In the case of haemodynamically stable patients, early video-assisted thoracic surgery is performed for retained haemothoraces (Grade B). Fixation of flail chest can be considered if mechanical ventilation for 48 h is probably required (Grade B). Fixation of sternal fractures is performed for displaced fractures with overlap or comminution, intractable pain or respiratory insufficiency (Grade D). Lung herniation, traumatic diaphragmatic rupture and pericardial rupture are life-threatening situations requiring prompt diagnosis and surgical advice. (Grades C and D). Tracheobronchial repair is mandatory in cases of tracheal tear >2 cm, oesophageal prolapse, mediastinitis or massive air leakage (Grade C). These evidence-based surgical indications for BCT management should support protocols for chest trauma management.

**Keywords:** Blunt chest trauma • Chest tube • Emergency department thoracotomy • Damage control • Videothoracoscopy • Rib and sternal fixation

#### INTRODUCTION

One-third of patients involved in a road traffic accident have a significant chest injury. Chest trauma is the leading cause of death after brain injury with an associated mortality up to 25%. It is the first cause of preventable death. Less than 10% of blunt chest injuries require operative intervention, such as thoracotomy or thoracoscopy [1–3].

This review aims to answer the most common questions in routine surgical practice during the first 48 h of management of blunt chest trauma (BCT). It will not take into account the vascular injuries, already subjected to recommendations. Every clinician involved in the management of chest trauma could be interested by this review, which deals with chest tube insertion, damage control surgery, chest wall reconstruction and tracheobronchial repair.

#### **METHODS**

Two authors (H.D.L. and X.B.D.J.) identified relevant manuscripts in Medline and Sciencedirect published since January 1994 to January 2014 concerning BCT. The Mesh terms used were as follows: 'Thorax/injuries', 'Thorax/surgery', 'Thoracoscopy/therapeutic use', 'Thoracostomy/therapeutic use'; 'Thoracotomy/therapeutic use'; 'Thoracic wall/surgery'; 'Hemothorax/surgery'; 'Pneumothorax/ surgery' and 'Bronchi/injuries'. Keywords used are as follows: 'blunt chest trauma'; 'traumatic hemothorax'; 'traumatic pneumothorax'; 'emergency department thoracotomy'; 'urgent thoracotomy'; 'videoassisted thoracic surgery AND trauma'; 'flail chest'; 'lung herniation'; 'diaphragmatic rupture'; 'pericardial rupture' and 'tracheobronchial injury'. Using the Preferred Reporting Items for Systematic reviews and Meta-Analyses (PRISMA) statement, we focused on the surgical management of thoracic trauma, excluded both child and vascular

© The Author 2014. Published by Oxford University Press on behalf of the European Association for Cardio-Thoracic Surgery. All rights reserved.

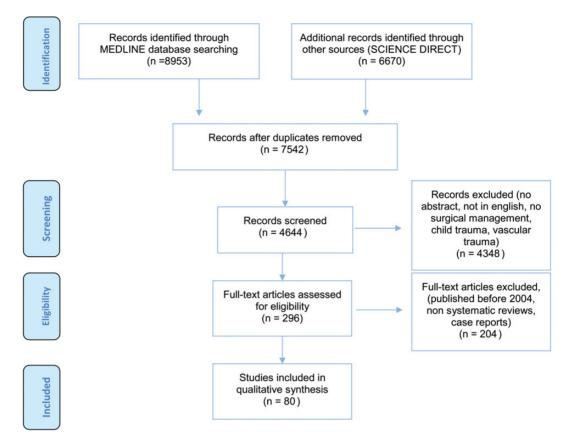

Figure 1: A preferred reporting items for systematic reviews and meta-analyses flow diagram.

injuries and selected only 80 original full text articles for this review (Fig. 1).

Practice guidelines levels of evidence and grades of recommendations used by the National Guideline Clearinghouse (www. guidelines.gov) have been applied.

Levels of evidence are as follows:

IA: evidence from meta-analysis of randomized controlled trial;

IB: evidence from at least one randomized controlled trial;

- IIA: evidence from at least one controlled study without randomization;
- IIB: evidence from at least one other type of quasiexperimental study;
- III: evidence from non-experimental descriptive studies, such as comparative studies, correlation studies and case-control studies;
- IV: evidence from expert committee reports or opinions or clinical experience of respected authorities, or both.

Grades of recommendations are as follows:

- A: directly based on Level I evidence;
- B: directly based on Level II evidence or extrapolated recommendations from Level I evidence;
- C: directly based on Level III evidence or extrapolated recommendations from Level I or II evidence;
- D: directly based on Level IV evidence or extrapolated recommendations from Level I, II or III evidence.

## RESULTS

#### Chest tube in blunt chest trauma management

**Traumatic pneumothorax: is chest tube insertion required?** Almost 90% of chest traumas are managed with a chest tube insertion [4] before any further consideration; this is done to maintain or regain respiratory and haemodynamic stability as recommended by the American College of Surgeons [5] and the British Thoracic Society [6]. The following three situations should be identified as indications of chest tube insertion in the first 48 h.

- (1) Tension pneumothorax
- (2) Traumatic symptomatic pneumothorax
- (3) Secondary worsening occult pneumothorax

Tension pneumothorax. A tension pneumothorax is the leading cause of preventable death in chest trauma [3]. The lack of breath sound, associated with subcutaneous emphysema and desaturation on mechanical ventilation, allows the diagnosis with a sensitivity close to 100% [7]. Neither clinical diagnosis nor treatment should be delayed. It is hardly recommended to perform immediate decompression by inserting a 5-cm large bore needle to the second intercostal space in the mid-clavicular line due to access and carrier reasons [8, 9]. Success of needle decompression (50–95%) depends on thickness of the chest wall. Chest tube insertion should systematically follow, placed safely in the fourth or fifth intercostal space in the anterior axillary line [6, 10]. Tension pneumothorax should be promptly diagnosed and treated by inserting a large bore needle in to the second intercostal space crossing the mid-clavicular line closely followed with a chest tube insertion (Grade D, extrapolated recommendations from Level III evidences).

Traumatic symptomatic pneumothorax. Management with a chest tube is recommended in case of traumatic pneumothorax associated with respiratory distress, shock or impaired vigilance because of the high probability of tension pneumothorax [8, 11]. According to advanced trauma life support (ATLS) courses, chest X-ray and ultrasound, in an extended focused assessment with sonography for trauma process, are sufficient for traumatic pneumothorax assessment [5]. Conservative treatment is possible in selected stable patients: carrying small pneumothoraces (<1.5 cm at the third rib), without underlying respiratory disease or need for positive pressure ventilation [12]. Nearly 10% of pneumothoraces managed conservatively require late chest tube insertion due to progressing pneumothorax without symptoms [11, 12].

All traumatic pneumothoraces should be considered for chest tube insertion. However, observation is possible for selected patients without respiratory disease or need for positive pressure ventilation presenting with small unilateral pneumothoraces (Grade D, Level IV evidences).

Secondary worsening of occult pneumothorax. Occult pneumothorax is, by definition, highlighted by a Computerized Tomography (CT) scan and not diagnosed by chest X-ray. It involves 2-16% of all chest trauma patients and up to 64% of patients in Intensive Care Unit (ICU) [13, 14]. The indication for chest tube insertion in this situation continues to be debated.

While some have proposed classification or radiological scores depending on the size of occult pneumothoraces in order to provide a prophylactic drainage [15, 16], none of the three last randomized controlled trials found any difference in terms of length of stay and mortality between tube thoracostomy and observation in occult pneumothoraces management [17-19]. The risk of tension pneumothoraces under mechanical ventilation in observation groups was acceptable without pneumothoraxrelated death [13-20]. No evidence supports the monitoring of occult pneumothoraces by repeated CT scan [17]. Moore published the largest prospective multicentre study including 569 BCTs with occult pneumothoraces. Twenty-one percent of patients were treated with chest drainage and 79% were monitored. Late drainage concerned 6% of patients (73 patients) due to the progression of pneumothoraces, haemothoraces or respiratory distress; only 14% of them (10 of 73) were under positive pressure ventilation. None presented with tension pneumothorax. Both length of hospital stay and length of ICU stay were longer in cases of late chest tube insertion. There was no difference in mortality between the two groups [20] (Table 1).

Occult pneumothoraces should be managed by observation with daily chest X-rays (Grade B, Level II evidences and extrapolated recommendations from Level I evidences).

Positive pressure ventilation is <u>not</u> an argument or indication for chest tube insertion in case of occult pneumothoraces (Grade C, Level III evidences and extrapolated recommendations from Level I evidences).

Traumatic haemothorax: is a chest tube insertion required? Traumatic haemothorax. In trauma management, any acute pleural effusion large enough to be detected on chest X-ray

References	Patients	Design	Outcomes	Key results	
				Chest tube	Observation
Brasel <i>et al</i> . (1999)	n = 39	RCT	PPV (%)	50	42.8
USA [17]			Late CT (%)	0	9.5
			Tension PTX (%)	0	0
			LOS (days)	5	8
			Death (%)	0	0
Wilson <i>et al</i> . (2009)	n = 68	Retrospective cohort study	PPV (%)	82.8	46.4
Canada [21]		, ,	Late CT (%)	0	0
			Tension PTX (%)	0	0
			LOS (days)	17.4	10*
			Death (%)	11.4	9.1
Ouellet <i>et al</i> . (2009)	n = 24	RCT	PPV (%)	100	100
Canada [18]			Late CT (%)	0	31
			Tension PTX (%)	0	0
			LOS (days)	10	16
			Death (%)	22	15
Lee <i>et al.</i> (2010)	n = 36	Retrospective cohort study	PPV (%)	100	22
China [16]			Late CT (%)	0	0
			Tension PTX (%)	0	0
			LOS (days)	NA	NA
			Death	37	0
Kirpatrick et al. (2013)	n = 90	RCT	PPV (%)	100	100
Canada [19]			Late CT (%)	0	20
			Tension PTX (%)	0	2
			LOS (days)	18	16
			Death (%)	4	4

 Table 1:
 Table of evidence: secondary worsening occult pneumothorax

LOE: level of evidence; PPV: positive pressure ventilation; CT: chest tube; PTX: pneumothorax; LOS: length of stay; NS: not significant; NA: not available. \*P < 0.05.

should be drained. It should be one to evaluate the volume of blood loss and to reduce the risk of clotted haemothorax, empyema or fibrothorax [5]. It is visible as a meniscus at a volume of 200 ml and as hemi-diaphragm obliteration at a volume of ~500 ml. According to ATLS courses and our clinical experience, traumatic haemothoraces >500 ml should be managed with a large bore chest tube.

All symptomatic traumatic haemothoraces or haemothoraces >500 ml should be treated by chest tube insertion (Grade D, Level IV evidences).

**Occult** haemothorax. Occult haemothorax is detected by CT scan and not by chest X-ray examination. It has been reported in 20–30% of severe BCT [22]. Simple X-ray monitoring should be recommended. Chest tube is inserted for increasing haemothorax or respiratory distress [22–24]. However, association of mechanical ventilation and/or occult pneumothorax (50% of cases) should not be considered as arguments for chest tube insertion [24]. The thickness of the haemothorax is an important prognostic factor: patients whose haemothorax thickness is >1.5 cm are four times more likely to undergo chest tube insertion [23, 24].

Occult haemothoraces should be managed with daily chest X-rays (Grade C, Level III evidences).

Chest tube insertion for blunt chest trauma: should antibiotics be used? Antibiotic prophylaxis before chest tube insertion remains a controversial issue in BCT. Following the Sanabria's work, Bosman et al. [25] published in 2012 a meta-analysis including 11 RCTs encompassing 1241 patients and 1234 chest tubes from 1979 to 2009. Penetrating trauma (69.4%) was more frequent. Antibiotic prophylaxis, using firstgeneration cephalosporins, decreases the incidence of overall infectious complications [odd ratio (OR): 0.24 (0.12-0.49)] and empyema [OR: 0.32 (0.17-0.61)] after chest tube insertion. In subgroup analysis, antibiotic therapy was effective in patients with penetrating chest trauma [OR: 0.28 (0.14-0.57)] but had no significant effect after BCT [OR: 1.30 (0.46-3.67)]. Moore et al. [26] concluded with lack of data to recommend antibiotic therapy in chest tube insertion for the Eastern Association for the Surgery of Trauma. In 2013, an observational prospective study, using the Post-Traumatic Retained Hemothorax database of the American Association for the Surgery of Trauma, points out three independent risk factors for pneumonia after thoracic drainage for post-traumatic haemothorax and/or pneumothorax: injury severity score (ISS) >25 [OR: 7.1; (3.1; 16.4), P < 0.001], BCT [OR: 3.5; (1.7; 7.2), P = 0.001] and lack of antibiotic prophylaxis during chest tube insertion [OR: 2.6; (1.30; 5.4), P = 0.01] [27]. Thus, the authors suggested a systematic antibiotic prophylaxis for severe BCT. Ideally given in the first 24 h (78), Cefazolin is preferred, in order to target Staphylococcus and Haemophilus influenzae [25, 27, 28].

Periprocedural antibiotics should be used to prevent chesttube-related infectious complication in both penetrating and BCT (Grade B, Level II evidences and extrapolated recommendations from Level I evidences).

### Haemostatic surgery in blunt chest trauma management

The need for surgical haemostasis during the first 48 h of BCT management depends on three levels of emergency:

- (1) First, 'in extremis' surgical exploration for an agonal patient, represented by Emergency Department Thoracotomy (EDT).
- (2) Secondly, urgent surgical exploration in a drained patient with active bleeding or haemodynamic instability. This is damage control thoracotomy (DCT).
- (3) Thirdly and finally, surgical exploration within the first 48 h, either to assess intra-thoracic injuries or to evacuate residual haemothoraces. These clinical situations represent the main indications for video-assisted thoracic surgery (VATS) in trauma.

Should emergency department thoracotomy be performed in blunt chest trauma management? EDT in chest trauma is indicated when the patient presents in cardiac arrest despite resuscitation. EDT allows both diagnosis and treatment of posttraumatic cardiorespiratory arrest. EDT provides a direct access to the heart, lungs and great vessels and should enable effective resuscitation (evacuation of pleural or pericardial effusion, open cardiac massage and cross-clamping the descending aorta) [29]. There are no Level I data on the usefulness of the EDT in BCT. For ethical reasons, it seems unlikely that there will ever be one.

Reviewing 25 years of published data and including more than 4600 patients, Rhee et al. shown that survival rate after EDT were up 8.8% in penetrating chest trauma compared with 1.4% in BCT [30]. Khorsandi et al. specifically evaluated EDT for BCT in a systematic review of 24 studies, 2 systematic reviews and 22 retrospective cohort series. The authors reported a survival rate from 0 to 6%. One study reported a higher survival rate (12.2%) [31], the majority of survivors were in a vegetative state [32]. Several authors agree to not perform EDT if no sign of life is noticed at the initial assessment [30, 33]. Recently, a prospective multicentre study of 18 US centres showed that the EDT appeared as 'futile' in three situations of chest trauma: (i) prehospital cardiopulmonary resuscitation exceeded 10 min without response after BCT, (ii) prehospital cardiopulmonary resuscitation exceeded 15 min without response after penetrating chest trauma and (c) persistence of an initial asystole without compressive pericardial effusion [34-36]. Powell et al. [37] suggested that the prehospital cardiopulmonary resuscitation should not exceed 5 min without response after BCT. Some suggest benefit of EDT in BCT with regard to organ retrieval [38].

No signs of life at the initial assessment and cardiopulmonary resuscitation duration >10 min should be considered as contraindications of EDT in BCT management (Grade C, Level III evidences and extrapolated level II evidences).

When should damage control thoracotomy be performed in blunt chest trauma management? The principle of damage control surgery, first developed in abdominal surgery, is to control during an initial and fast procedure, an ongoing bleeding in the presence of the 'lethal triad': acidosis, coagulopathy and hypothermia. Applied to chest trauma, intra-thoracic injuries require simpler, faster and more definitive procedure to stop bleeding or air leak process. Like EDT developed for agonal patients, DCT aims to manage casualties with haemorrhagic shock or massive air leakage with a standardized approach of the heart, lungs or great vessels. Abbreviated thoracotomy performed for lifethreatening injury decreases the predicted 59% mortality rate to an actual 36% mortality rate [39]. In BCT management, DCT should be considered for patients with ongoing bleeding, haemodynamic instability or massive air leakage. However, most studies did not specify the mechanism of injury and included both blunt and penetrating trauma. Karmy-Jones et al. [40] stated that the mortality rate increased with drain flow and suggest considering a bleeding of 1500 ml/24 h as an indication for thoracotomy regardless of the mechanism of injury. ATLS courses recommend to choose thoracotomy if chest tube output exceeds 1500 ml/24 h or 200 ml/h over three consecutive hours in case of haemodynamic stability [5]. Thoracotomy for BCT is associated with 3–10 times higher mortality than penetrating chest trauma, primarily due to systemic injuries [41, 42]. Non-therapeutic thoracotomies are more frequent in BCT and should not be considered on the basis of chest tube output alone [41].

In BCT management, DCT should be performed for either massive air leakage or refractive shock or ongoing chest bleeding enhanced by chest tube output >1500 ml initially or >200 ml/h for 3 h (Grade D, Level IV evidences and extrapolated from Level III evidences).

When should video-assisted thoracic surgery be performed in blunt chest trauma management? Indications of VATS have been extended to the management of chest trauma in the 1990s for diagnostic and therapeutic purposes. Its feasibility has been demonstrated in several prospective and retrospective studies [43-48]. This approach has a number of pros: chest exploration, minimally invasive surgery, chest tube setting and reduced postoperative pain. Trauma surgeons use it for different indications in haemodynamically stable patients: empyema, persistent pneumothorax, retained haemothorax, mediastinal and diaphragmatic exploration. For this review, only persistent pneumothorax, retained haemothorax, diaphragmatic and pleuropericardial ruptures are described. Persistent pneumothorax associates persistent air leak and radiological pneumothorax within 72 h after chest tube insertion. Two retrospective studies demonstrated the economic value of early VATS in this indication [49, 50]. A retained haemothorax is a persistent effusion after chest tube insertion on chest X-ray examination. For several authors retained haemothorax over 300 ml should be considered for surgery because 20-30% of these are associated with empyema and/or pneumonia [51-53]. The American Association for the Surgery of Trauma published the most important prospective study concerning the surgical management of retained haemothorax in BCT with a 328-patient cohort [51]. About 33% of the patients underwent VATS, 25% required more than two procedures and 5% over three procedures to obtain a complete washout. Thoracotomy for failed VATS was necessary for 20% of the patients. Independent factors of success were as follows: no diaphragmatic wound, periprocedural antibiotic therapy during chest tube insertion and retained haemothorax less than 900 ml. Two randomized studies considered VATS as beneficial for retained haemothorax [43, 54]. Meyer et al. compared VATS vs a second chest tube insertion, over a period of 4 years, including 39 patients in each group. VATS decreased the length of chest drainage (2.53 vs 4.50 days, P < 0.02), length of stay after randomization (3.60 vs 7.21 days, P < 0.02), overall length of stay (5.40 vs 8.13 days, P < 0.02) and hospital costs (\$7689 vs \$13,273, P < 0.02). Conversely, the second chest tube insertion was associated with a high failure rate and led to a secondary surgical treatment in  $\sim$ 40% of cases. VATS should be preferred over second chest tube insertion for management of retained haemothorax [54]. Cobanoglu et al. [43] compared chest tube insertion vs VATS in first line therapy for BCT, over a period of 2 years, randomizing 60 patients. VATS decreased the length of stay and the number of reoperation (chest tube insertion, thoracoscopy and thoracotomy). In the chest tube group, indications of reoperation were clotted haemothorax (23%), empyema (13%), fibrothorax (6%) and ongoing bleeding over 100 ml/h (3%). Furthermore, time to surgery seems to be important: Smith et al. [44] suggested to perform the procedure in the first 5 days, Vassiliu et al. [46] insisted that surgery would be easier during the first 3 days after trauma, while the protocol performed by Fabrucci et al. [45] found a net profit for systematic VATS in the first 48 h for both persistent pneumothorax and retained haemothorax with ongoing bleeding >100 ml/h (Table 2). In case of haemodynamically stable patients, early VATS

should be performed for retained haemothoraces (Grade B, Level II evidences and extrapolated recommendations from Level I evidence).

References	Patients	Design	Outcomes	Key results	
				СТ	VATS
Meyer <i>et al</i> . (1997)	n = 39	RCT	Reoperation	42%	0%
USA [54]	BCT = 15%		CT duration	4.5	2.53
	Indication: RH		LOS	8.13	5.4*
Schermer et al. (1999)	n = 39	Prospective cohort study	Reoperation	22.2	0 <sup>a</sup>
USA [50]	BCT = 70%		CT duration	11.8	8.1*
	Indication: PP		LOS	16.5	8.4*
Fabbrucci <i>et al.</i> (2008)	n = 81	Retrospective cohort study	Reoperation	0	0
Italy [45]	BCT = 97%		CT duration	5.7	6,3
,	Indication: PP, RH		LOS	7	7
DuBose <i>et al.</i> (2011) USA [52]	n = 328 BCT = 49% Indication: RH	Prospective cohort study	Reoperation	35.2	30
Cobanoğlu U <i>et al</i> . (2011)	n = 60	RCT	Reoperation	50	0
Turkey [43]	BCT = 62%		CT duration	7.19	4.84*
	Indication: RH		LOS	7.19	4.84*

RH: retained haemothorax; PP: persistent pneumothorax; BCT: blunt chest trauma.

<sup>a</sup>Eleven patients with persistent air leak were excluded from VATS: 4 due to injuries requiring further ICU stay, 3 due to pneumonia, 2 patients were too small for dual lumen intubation and 2 needed further operations. \*P < 0.05. 5

 Table 2:
 Table of evidence for VATS

# Chest wall reconstruction in blunt chest trauma management

# Ribs and sternal fractures: is open reduction and internal fixation needed?

Flail chest. Flail chest corresponds to three or more consecutive fractured ribs, causing paradoxical respiration in a typical clinical setting. Since the 1970s, surgical fixations have been developed in order to decrease chest pain, length of mechanical ventilation and overall related infectious complications [55-60]. However, there are only three prospective randomized studies comparing medical and surgical strategies [61-63]. Tanaka et al. [61] randomized 37 patients into two groups: surgical stabilization (Judet staples) vs internal stabilization by positive pressure ventilation. All patients had at least six rib fractures and sustained positive pressure ventilation for 5 days. Eighteen patients were randomized in the surgery group and 19 in the internal stabilization group. Surgical treatment decreased significantly the length of mechanical ventilation (10.8 vs 18.3 days), length of stay in ICU (16.5 vs 26.8 days) and the rate of pneumonia (22 vs 90%). Economic outcomes favoured the surgical strategy. In another study performed by Granetzny et al. [62], 40 patients were randomized into two groups: surgical stabilization vs external stabilization with strapping. Patients were randomized within 24 h after admission. Similar clinically significant results were found regarding length of mechanical ventilation (2 vs 12 days), ICU length of stay (9.6 vs 14.6 days) and the rate of pneumonia (10 vs 50%). This study also reported better lung function tests at 2-month follow-up for the group receiving surgical stabilization. In 2013, Slobogean et al. published a meta-analysis of 11 studies comparing surgical treatment vs conservative treatment, published between 1972 and 2009, with 753 patients. Surgery decreased the length of mechanical ventilation (8 days) and the incidence of pneumonia [OR: 0.18; (0.11-0.32)]. Similar results were found by Leinicke et al. [64]. One of the main limits according to this meta-analysis was the mix of several techniques and indications. In fact, there was a huge variance in the indications: thoracotomy performed for another reason, need for positive pressure ventilation, unsuccessful non-operative treatment, bilateral flail chest, chest wall deformity or paradoxical movement. Several surgical techniques were also used such as K wires, sutures, plates, Judet or Adkin struts. Only two cohort studies evaluated chest pain and concluded two non-significant results [65]. At last, Marasco et al. [63] published recently a well-designed controlled trial but only ICU length of stay was significantly reduced in the operative group (11.9 vs 15 days, P = 0.03). They included patients with three or more consecutive rib fractures who were ventilator-dependent for probably >48 h (Table 3).

For flail chest, early surgical stabilization can be considered in patients who would require mechanical ventilation for >48 h (Grade B, extrapolated recommendations from Level I evidences).

Isolated sternal fracture. Included in seat belt syndrome, sternal fractures are a common injury of motorized vehicle accidents. Two patterns are described with a difference in terms of morbidity and mortality: the isolated sternal fracture (ISF), often described as a benign entity, and the non-isolated sternal fracture (NISF), whose morbidity is related to associated injuries. A review of US National Trauma Database highlighted that sternal fractures are representative of severe trauma (56% with ISS >15) associated with a high mortality rate (7.9%) related to associated injuries: myocardial contusion (4%), rib fractures (58%), lung contusions (3%),

pneumothorax (22%), thoracic or lumbar vertebrae fractures (22 and 16%) [66]. To assess sternal fractures, it is mandatory to look for associated injuries by chest X-ray examination, standard 12-lead electrocardiogram and cardiac troponin I assay. In a systematic review published in 2003, Sybrandy et al. showed that patients with normal electrocardiogram and normal troponin assay can be safely discharged [67]. Reasons for admission for ISFs are pain control (50%), dyspnoea (3%) or abnormal electrocardiogram or cardiac enzymes (40%), requiring complementary exploration by transthoracic ultrasound or CT scan. Control of pain and control of respiratory involvement are the goals of sternal fractures management. In most cases, conservative treatment is sufficient and only selected patients should undergo an intervention (2%) [68]. Most surgeons consider that sternal fractures fixation is relevant for selected patients who present with non-union fracture (over 6 weeks) or lung herniation [69]. However, surgical indications in the first 48 h are unstable, comminuted and/or displaced (overlap) fractures, causing intractable pain or dyspnoea. Uncomplicated pericardial effusion is not associated with an adverse outcome and is not an indication for surgery [70].

Early open reduction and internal fixation of sternal fractures should be performed when displaced sternal fractures with overlap or when comminution, intractable pain or respiratory insufficiency is present. (Grade D, extrapolated recommendations from Level III evidences).

**Should traumatic lung herniation be repaired?** Incarcerated lung herniation is a life-threatening situation. It can be a consequence of parietal defects often related to seat belt syndrome. Clinical findings associate chest tenderness, respiratory distress and parasternal hernias. Delayed diagnosis is possible in obese people and CT scan contributes to the diagnosis. In these complex and rare cases, the level of evidence is based only on reported cases (300 cases reported to date). Non-operative treatment seems feasible [71, 72], but an operative strategy is preferred for incarcerated or large lung herniations. Sometimes, parietal reconstruction using prosthetic material is the only option to restore respiratory mechanics in large chest wall deformity. Costal cartilages and/or fractured ends should be brought together over the mesh by absorbable sutures. VATS could be used for less extended injuries.

Early surgery should be considered for lung herniation based upon size, incarceration and respiratory distress (Grade D, Level IV evidence).

What is the best surgical strategy for diaphragmatic ruptures? Traumatic diaphragmatic rupture (TDR) is present in 0.2–4% of admissions for chest or abdominal trauma. Nearly 70% of TDR sits on the left side. Approximately, 10–20% of TDRs are diagnosed after 48 h [73]. For diaphragmatic wounds, the sensibility of conventional radiological examinations is low: 30% of TDR diagnoses are missed by chest X- ray [74]. CT scan remains a gold standard to detect TDR in BCT [75]. Whatever the side, TDR is a formal indication for surgical repair. Progression leads to hollow organs herniation. Time to surgical repair depends on respiratory and haemodynamic status and associated injuries of the patient. Once diagnosed, the repair should be performed as soon as the patient's status allows it. Right and left TDR are similar in terms of morbidity and mortality [76].

The choice of surgical approach remains controversial: abdominal or thoracic approach? It is closely related to patient's haemodynamic status, associated injuries and surgeon's experience. There is no Level I evidence supporting an approach to

Table 3:	Table of evidence:	surgical fix	ation of flail chest
----------	--------------------	--------------	----------------------

References	Patients	Design	Outcomes	Key results	
				OT	NOT
Ahmed <i>et al</i> . (1995) UAE [55]	n = 64	Retrospective cohort study	DMV (days) ICULOS (days) Pneumonia (%)	3.9 9 15	15 21 50
Karev (1997) Ukraine [56]	n = 40	Retrospective cohort study	Mortality (%) DMV (days) ICULOS (days) Pneumonia (%)	8 2.3 NA 15	29 6.3* NA 34*
Voggenreiter (1998) Germany [57]	N = 20	Retrospective cohort study	Mortality (%) DMV (days) ICULOS (days) Pneumonia (%)	22.5 6.5 NA 15	46 <sup>†</sup> 27* NA 39*
Tanaka <i>et al.</i> (2002) Japan [ <mark>61</mark> ]	n = 37	RCT	Mortality (%) DMV (days) ICULOS (days) Pneumonia (%)	NA 10.8 16.5 24	NA 18* 27* 77*
Balci <i>et al.</i> (2004) Turkey [58]	n = 64	Retrospective cohort study	Mortality (%) DMV (days) ICULOS (days) Pneumonia (%)	24 NA 3.1 NA NA	NA 7.2 NA NA
Granetzny <i>et al.</i> (2005) Germany <mark>[62</mark> ]	n = 40	RCT	Mortality (%) DMV (days) ICULOS (days) Pneumonia (%)	11 2 9 10	27 12 14 50
Nirula <i>et al.</i> (2006) USA [59]	n = 60	Prospective controlled study	Mortality (%) DMV (days) ICULOS (days) Pneumonia (%)	10 6.5 12.1 NA	15 11.2* 14.1 NA
Althausen <i>et al</i> . (2011) USA [60]	n = 50	Retrospective controlled study	Mortality (%) DMV (days) ICULOS (days) Pneumonia	NA 4.1 7.59 4.55	NA 9.7* 9.68 25*
Marasco <i>et al.</i> (2013) USA [63]	n = 46	RCT	Mortality DMV (days) ICULOS (days) Pneumonia (%)	0 6.3 13.5 48	0 7.5 18.7* 74
Slobogean <i>et al</i> . (2013) USA [65]	n = 732; 11 studies	Meta- analysis	Mortality (%) DMV (days) ICULOS (days) Pneumonia	0 -7.5; 95% Cl : -9.9 to -5 -4.8; 95% Cl : -1.6 to -7.9 OR: 0.18; (0.11-0.32)	4
Leinicke <i>et al.</i> (2013) USA [64]	n = 538; 9 studies	Meta-analysis	Mortality DMV (days) ICULOS (days) Pneumonia Mortality	OR: 0.31; (0.20-0.48) -4.52; (-5.54 to -3.5) -3.40; (-6.0 to -0.80) RR: 0.45; (0.29-0.67) RR: 0.43; (0.28-0.69)	

DMV: duration of mechanical ventilation (days); ICULOS: intensive care unit length of stay (days); RR: relative risk. \*P < 0.05.

another. Williams *et al.* [76] in a retrospective study with 732 patients with TDR, showed that need for thoracotomy is an important and significant predictor of mortality. Several authors argue to perform laparotomy first in order to repair all TDRs, sequels of abdominal organ entrapment, and associated abdominal injury, most commonly splenic rupture [77]. The choice of technique, conventional surgery or minimally invasive approach, depends only on the experience of the surgeon. Feasibility studies were performed but they remain insufficient to make any recommendation.

Based on retrospectives studies, three patterns can be described for surgical indications in the first 48 h:

(1) For TDR in unstable patients and/or abdominal associated injury: laparotomy is mandatory.

- (2) For TDR in stable patients without abdominal and/or thoracic associated injuries: thoracotomy should be performed. Or, as an alternative, mini invasive approach such as VATS could be proposed.
- (3) When TDR is suspected in a stable patient without thoracic or abdominal injury, VATS or laparoscopy is required for diagnosis and treatment.

TDR is a life-threatening situation requiring both early diagnosis and surgical intervention (Grade C, Level III evidences).

Should traumatic pericardial rupture be repaired? VATS has proved its usefulness in BCT management for pericardial rupture as well as diaphragmatic rupture. Pericardial rupture is associated with a high mortality. Radiological diagnosis is rare and difficult. Only 20% of pericardial ruptures are diagnosed preoperatively while VATS allows both diagnosis and treatment. The level of evidence is based only on case reports.

Urgent surgery should be performed in suspected pericardial rupture (Grade D, Level IV evidences).

## Tracheobronchial repair in blunt chest trauma management

Is surgical repair needed for tracheobronchial injury? Tracheobronchial injuries (TBIs) are involved in 0.8-2.8% of deaths secondary to road traffic accidents. The TBI-related pre-hospital mortality is  $\sim$ 80%, whereas hospital mortality is <10%. In 80% of cases, TBIs are located on an area covering two inches above and below the carina, whereas 20% are located at the laryngotracheal junction. These two points of attachment of the trachea are subjected to either a widening of their diameter in a transverse abrupt compression of the rib cage, an anteroposterior mobilization of the lungs during abrupt deceleration or a closed glottis related barotraumatism. Clinical findings of TBI are subcutaneous emphysema, respiratory distress, dysphonia or haemopty-<u>sis.</u> The typical pattern is a complete lack of lung re-expansion <mark>after chest tube drainage for pneumothorax.</mark> Need for surgical repair evaluated on retrospective series, is based on the risk of airway obstruction, massive air leak and mediastinitis [78-80]. Overall, surgery is performed after bronchoscopic evaluation: tracheal tear >2 cm and/or prolapse of oesophageal wall or pericardial fat and/or mediastinitis, combined with massive air leak (persistent pneumothorax, acute bilateral pneumothorax, increasing pneumomediastinum or extensive subcutaneous emphysema). In the case of both tracheobronchial and oesophageal injuries, surgery is mandatory.

Bronchoscopy is the first step in blunt TBI management. It allows correct airway control and indicates surgical repair in case of tracheal tear >2 cm, oesophageal prolapse and mediastinitis. Massive air leak (increasing pneumomediastinum or subcutaneous emphysema or persistent pneumothorax despite adequate drainage) indicates for prompt surgical repair (Grade C, Level III evidences).

### CONCLUSION

Like in other surgical fields, technological progress changes the art and craft of trauma surgery. Concerning BCT, even if EDT could never be supported by level I evidence for ethical reasons, it should be considered for patients with signs of life at initial assessment in the first 10 min of cardiopulmonary resuscitation. Recent studies demonstrate some benefits of old surgical practices like flail chest fixation. VATS is a new surgical approach in trauma management and should be a useful tool for trauma surgeons.

These evidence-based surgical indications for early BCT management, excluding vascular injuries, should support protocols for chest trauma management.

Conflict of interest: none declared.

#### REFERENCES

- LoCicero J III, Mattox KL. Epidemiology of chest trauma. Surg Clin North Am 1989;69:15–9.
- [2] Shorr RM, Crittenden M, Indeck M, Hartunian SL, Rodriguez A. Blunt thoracic trauma. Analysis of 515 patients. Ann Surg 1987;206:200–5.

- [3] Kleber C, Giesecke MT, Tsokos M, Haas NP, Buschmann CT. Traumarelated preventable deaths in Berlin 2010: need to change prehospital management strategies and trauma management education. World J Surg 2013;37:1154-61.
- [4] Bailey RC. Complications of tube thoracostomy in trauma. J Accid Emerg Med 2000;17:111-4.
- [5] American College of Trauma, Comitte on Trauma. Advanced Trauma Life Support- Student Course Manual. 9th edn. 2012;94-121.
- [6] Laws D, Neville E, Duffy J, Pleural Diseases Group, Standards of Care Committee, British Thoracic Society. BTS guidelines for the insertion of a chest drain. Thorax 2003;58(Suppl 2):ii53–9.
- [7] Leigh-Smith S, Harris T. Tension pneumothorax-time for a re-think? Emerg Med J EMJ 2005;22:8-16.
- [8] Beckett A, Savage E, Pannell D, Acharya S, Kirkpatrick A, Tien HC. Needle decompression for tension pneumothorax in Tactical Combat Casualty Care: do catheters placed in the midaxillary line kink more often than those in the midclavicular line? J Trauma 2011;71(5 Suppl 1): S408-12.
- [9] Fitzgerald M, Mackenzie CF, Marasco S, Hoyle R, Kossmann T. Pleural decompression and drainage during trauma reception and resuscitation. Injury 2008;39:9–20.
- [10] MacDuff A, Arnold A, Harvey J, BTS Pleural Disease Guideline Group. Management of spontaneous pneumothorax: British Thoracic Society Pleural Disease Guideline 2010. Thorax 2010;65(Suppl 2):ii18-31.
- [11] Baumann MH, Strange C, Heffner JE, Light R, Kirby TJ, Klein J et al. Management of spontaneous pneumothorax: an American College of Chest Physicians Delphi consensus statement. Chest 2001;119: 590-602.
- [12] Johnson G. Traumatic pneumothorax: is a chest drain always necessary? J Accid Emerg Med 1996;13:173-4.
- [13] Guerrero-López F, Vázquez-Mata G, Alcázar-Romero PP, Fernández-Mondéjar E, Aguayo-Hoyos E, Linde-Valverde CM. Evaluation of the utility of computed tomography in the initial assessment of the critical care patient with chest trauma. Crit Care Med 2000;28:1370–5.
- [14] Marts B, Durham R, Shapiro M, Mazuski JE, Zuckerman D, Sundaram M et al. Computed tomography in the diagnosis of blunt thoracic injury. Am J Surg 1994;168:688–92.
- [15] De Moya MA, Seaver C, Spaniolas K, Inaba K, Nguyen M, Veltman Y et al. Occult pneumothorax in trauma patients: development of an objective scoring system. J Trauma 2007;63:13-7.
- [16] Lee RKL, Graham CA, Yeung JHH, Ahuja AT, Rainer TH. Occult pneumothoraces in Chinese patients with significant blunt chest trauma: radiological classification and proposed clinical significance. Injury 2012;43: 2105-8.
- [17] Brasel KJ, Stafford RE, Weigelt JA, Tenquist JE, Borgstrom DC. Treatment of occult pneumothoraces from blunt trauma. J Trauma 1999;46:987-90; discussion 990-991.
- [18] Ouellet JF, Trottier V, Kmet L, Rizoli S, Laupland K, Ball CG et al. The OPTICC trial: a multi-institutional study of occult pneumothoraces in critical care. Am J Surg 2009;197:581-6.
- [19] Kirkpatrick AW, Rizoli S, Ouellet J-F, Roberts DJ, Sirois M, Ball CG et al. Occult pneumothoraces in critical care: a prospective multicenter randomized controlled trial of pleural drainage for mechanically ventilated trauma patients with occult pneumothoraces. J Trauma Acute Care Surg 2013;74:747-54; discussion 754-755.
- [20] Moore FO, Goslar PW, Coimbra R, Velmahos G, Brown CVR, Coopwood TB Jr et al. Blunt traumatic occult pneumothorax: is observation safe?-results of a prospective, AAST multicenter study. J Trauma 2011;70: 1019-23; discussion 1023-1025.
- [21] Wilson H, Ellsmere J, Tallon J, Kirkpatrick A. Occult pneumothorax in the blunt trauma patient: tube thoracostomy or observation? Injury 2009;40: 928-31.
- [22] Stafford RE, Linn J, Washington L. Incidence and management of occult hemothoraces. Am J Surg 2006;192:722–6.
- [23] Bilello JF, Davis JW, Lemaster DM. Occult traumatic hemothorax: when can sleeping dogs lie? Am J Surg 2005;190:841-4.
- [24] Mahmood J, Abdelrahman H, Al-Hassani A, Nabir S, Sebastian M, Maull K. Clinical management of occult hemothorax: a prospective study of 81 patients. Am J Surg 2011;201:766–9.
- [25] Bosman A, de Jong MB, Debeij J, van den Broek PJ, Schipper IB. Systematic review and meta-analysis of antibiotic prophylaxis to prevent infections from chest drains in blunt and penetrating thoracic injuries. Br J Surg 2012;99:506–13.
- [26] Moore FO, Duane TM, Hu CKC, Fox AD, McQuay N Jr, Lieber ML et al. Presumptive antibiotic use in tube thoracostomy for traumatic

hemopneumothorax: an Eastern Association for the Surgery of Trauma practice management guideline. J Trauma Acute Care Surg 2012;73(5 Suppl 4):S341-4.

- [27] Bradley M, Okoye O, DuBose J, Inaba K, Demetriades D, Scalea T et al. Risk factors for post-traumatic pneumonia in patients with retained haemothorax: results of a prospective, observational AAST study. Injury 2013;44:1159-64.
- [28] Sanabria A, Valdivieso E, Gomez G, Echeverry G. Prophylactic antibiotics in chest trauma: a meta-analysis of high-quality studies. World J Surg 2006;30:1843-7.
- [29] Working Group, Ad Hoc Subcommittee on Outcomes, American College of Surgeons. Committee on Trauma. Practice management guidelines for emergency department thoracotomy. Working Group, Ad Hoc Subcommittee on Outcomes, American College of Surgeons-Committee on Trauma. J Am Coll Surg 2001;193:303–9.
- [30] Rhee PM, Acosta J, Bridgeman A, Wang D, Jordan M, Rich N. Survival after emergency department thoracotomy: review of published data from the past 25 years. J Am Coll Surg 2000;190:288–98.
- [31] Pahle AS, Pedersen BL, Skaga NO, Pillgram-Larsen J. Emergency thoracotomy saves lives in a Scandinavian hospital setting. J Trauma 2010;68: 599-603.
- [32] Khorsandi M, Skouras C, Shah R. Is there any role for resuscitative emergency department thoracotomy in blunt trauma? Interact CardioVasc Thorac Surg 2013;16:509-16.
- [33] Lustenberger T, Labler L, Stover JF, Keel MJB. Resuscitative emergency thoracotomy in a Swiss trauma centre. Br J Surg 2012;99:541–8.
- [34] Moore EE, Knudson MM, Burlew CC, Inaba K, Dicker RA, Biffl WL et al. Defining the limits of resuscitative emergency department thoracotomy: a contemporary Western Trauma Association perspective. J Trauma 2011; 70:334-9.
- [35] Burlew CC, Moore EE, Moore FA, Coimbra R, McIntyre RC Jr, Davis JW et al. Western Trauma Association critical decisions in trauma: resuscitative thoracotomy. J Trauma Acute Care Surg 2012;73:1359–63.
- [36] Seamon MJ, Chovanes J, Fox N, Green R, Manis G, Tsiotsias G et al. The use of emergency department thoracotomy for traumatic cardiopulmonary arrest. Injury 2012;43:1355–61.
- [37] Powell DW, Moore EE, Cothren CC, Ciesla DJ, Burch JM, Moore JB et al. Is emergency department resuscitative thoracotomy futile care for the critically injured patient requiring prehospital cardiopulmonary resuscitation? J Am Coll Surg 2004;199:211–5.
- [38] Schnüriger B, Inaba K, Branco BC, Salim A, Russell K, Lam L et al. Organ donation: an important outcome after resuscitative thoracotomy. J Am Coll Surg 2010;211:450–5.
- [39] Vargo DJ, Battistella FD. Abbreviated thoracotomy and temporary chest closure: an application of damage control after thoracic trauma. Arch Surg Chic III 1960 2001;136:21-4.
- [40] Karmy-Jones R, Jurkovich GJ, Nathens AB, Shatz DV, Brundage S, Wall MJ Jr et al. Timing of urgent thoracotomy for hemorrhage after trauma: a multicenter study. Arch Surg Chic III 1960 2001;136:513–8.
- [41] Hoth JJ, Scott MJ, Bullock TK, Stassen NA, Franklin GA, Richardson JD. Thoracotomy for blunt trauma: traditional indications may not apply. Am Surg 2003;69:1108–11.
- [42] Karmy-Jones R, Jurkovich GJ, Shatz DV, Brundage S, Wall MJ Jr, Engelhardt S *et al.* Management of traumatic lung injury: a Western Trauma Association Multicenter review. J Trauma 2001;51: 1049-53.
- [43] Cobanoğlu U, Sayir F, Mergan D. Should videothorascopic surgery be the first choice in isolated traumatic hemothorax? A prospective randomized controlled study. Ulus Travma Ve Acil Cerrahi Derg Turk J Trauma Emerg Surg TJTES 2011;17:117-22.
- [44] Smith JW, Franklin GA, Harbrecht BG, Richardson JD. Early VATS for blunt chest trauma: a management technique underutilized by acute care surgeons. J Trauma 2011;71:102-5; discussion 105-107.
- [45] Fabbrucci P, Nocentini L, Secci S, Manzoli D, Bruscino A, Fedi M et al. Video-assisted thoracoscopy in the early diagnosis and management of post-traumatic pneumothorax and hemothorax. Surg Endosc 2008;22: 1227-31.
- [46] Vassiliu P, Velmahos GC, Toutouzas KG. Timing, safety, and efficacy of thoracoscopic evacuation of undrained post-traumatic hemothorax. Am Surg 2001;67:1165-9.
- [47] Heniford BT, Carrillo EH, Spain DA, Sosa JL, Fulton RL, Richardson JD. The role of thoracoscopy in the management of retained thoracic collections after trauma. Ann Thorac Surg 1997;63:940–3.
- [48] Liu DW, Liu HP, Lin PJ, Chang CH. Video-assisted thoracic surgery in treatment of chest trauma. J Trauma 1997;42:670–4.

- [49] Carrillo EH, Schmacht DC, Gable DR, Spain DA, Richardson JD. Thoracoscopy in the management of posttraumatic persistent pneumothorax. J Am Coll Surg 1998;186:636–9; discussion 639–640.
- [50] Schermer CR, Matteson BD, Demarest GB III, Albrecht RM, Davis VH. A prospective evaluation of video-assisted thoracic surgery for persistent air leak due to trauma. Am J Surg 1999;177:480-4.
- [51] DuBose J, Inaba K, Okoye O, Demetriades D, Scalea T, O'Connor J et al. Development of posttraumatic empyema in patients with retained hemothorax: results of a prospective, observational AAST study. J Trauma Acute Care Surg 2012;73:752–7.
- [52] DuBose J, Inaba K, Demetriades D, Scalea TM, O'Connor J, Menaker J et al. Management of post-traumatic retained hemothorax: a prospective, observational, multicenter AAST study. J Trauma Acute Care Surg 2012;72: 11-22; discussion 22-24; quiz 316.
- [53] Karmy-Jones R, Holevar M, Sullivan RJ, Fleisig A, Jurkovich GJ. Residual hemothorax after chest tube placement correlates with increased risk of empyema following traumatic injury. Can Respir J 2008;15:255-8.
- [54] Meyer DM, Jessen ME, Wait MA, Estrera AS. Early evacuation of traumatic retained hemothoraces using thoracoscopy: a prospective, randomized trial. Ann Thorac Surg 1997;64:1396-400; discussion 1400-1401.
- [55] Ahmed Z, Mohyuddin Z. Management of flail chest injury: internal fixation vs endotracheal intubation and ventilation. J Thorac Cardiovasc Surg 1995; 110:1676-80.
- [56] Karev DV. Operative management of the flail chest. Wiad Lek Wars Pol 1960 1997;50(Suppl 1 Pt 2):205-8.
- [57] Voggenreiter G, Neudeck F, Aufmkolk M, Obertacke U, Schmit-Neuerburg KP. Operative chest wall stabilization in flail chest–outcomes of patients with or without pulmonary contusion. J Am Coll Surg 1998;187:130–8.
- [58] Balci AE, Eren S, Cakir O, Eren MN. Open fixation in flail chest: review of 64 patients. Asian Cardiovasc Thorac Ann 2004;12:11–5.
- [59] Nirula R, Allen B, Layman R, Falimirski ME, Somberg LB. Rib fracture stabilization in patients sustaining blunt chest injury. Am Surg 2006;72: 307-9.
- [60] Althausen PL, Shannon S, Watts C, Thomas K, Bain MA, Coll D et al. Early surgical stabilization of flail chest with locked plate fixation. J Orthop Trauma 2011;25:641–7.
- [61] Tanaka H, Yukioka T, Yamaguti Y, Shimizu S, Goto H, Matsuda H et al. Surgical stabilization of internal pneumatic stabilization? A prospective randomized study of management of severe flail chest patients. J Trauma 2002;52:727–32; discussion 732.
- [62] Granetzny A, Abd El-Aal M, Emam E, Shalaby A, Boseila A. Surgical versus conservative treatment of flail chest. Evaluation of the pulmonary status. Interact CardioVasc Thorac Surg 2005;4:583–7.
- [63] Marasco SF, Davies AR, Cooper J, Varma D, Bennett V, Nevill R et al. Prospective randomized controlled trial of operative rib fixation in traumatic flail chest. J Am Coll Surg 2013;216:924–32.
- [64] Leinicke JA, Elmore L, Freeman BD, Colditz GA. Operative management of rib fractures in the setting of flail chest: a systematic review and meta-analysis. Ann Surg 2013;258:914–21.
- [65] Slobogean GP, MacPherson CA, Sun T, Pelletier M-E, Hameed SM. Surgical fixation vs nonoperative management of flail chest: a metaanalysis. J Am Coll Surg 2013;216:302-311.e1.
- [66] Oyetunji TA, Jackson HT, Obirieze AC, Moore D, Branche MJ, Greene WR et al. Associated injuries in traumatic sternal fractures: a review of the National Trauma Data Bank. Am Surg 2013;79:702-5.
- [67] Sybrandy KC, Cramer MJM, Burgersdijk C. Diagnosing cardiac contusion: old wisdom and new insights. Heart Br Card Soc 2003;89:485-9.
- [68] Potaris K, Gakidis J, Mihos P, Voutsinas V, Deligeorgis A, Petsinis V. Management of sternal fractures: 239 cases. Asian Cardiovasc Thorac Ann 2002;10:145-9.
- [69] Mayberry JC, Ham LB, Schipper PH, Ellis TJ, Mullins RJ. Surveyed opinion of American trauma, orthopedic, and thoracic surgeons on rib and sternal fracture repair. J Trauma 2009;66:875-9.
- [70] Bu'Lock FA, Prothero A, Shaw C, Parry A, Dodds CA, Keenan J et al. Cardiac involvement in seatbelt-related and direct sternal trauma: a prospective study and management implications. Eur Heart J 1994;15:1621–7.
- [71] Scullion DA, Negus R, al-Kutoubi A. Case report: extrathoracic herniation of the lung with a review of the literature. Br J Radiol 1994;67:94-6.
- [72] François B, Desachy A, Cornu E, Ostyn E, Niquet L, Vignon P. Traumatic pulmonary hernia: surgical versus conservative management. J Trauma 1998;44:217–9.
- [73] Morgan BS, Watcyn-Jones T, Garner JP. Traumatic diaphragmatic injury. J R Army Med Corps 2010;156:139-44.
- [74] Shanmuganathan K, Killeen K, Mirvis SE, White CS. Imaging of diaphragmatic injuries. J Thorac Imaging 2000;15:104–11.

- [75] Bocchini G, Guida F, Sica G, Codella U, Scaglione M. Diaphragmatic injuries after blunt trauma: are they still a challenge? Reviewing CT findings and integrated imaging. Emerg Radiol 2012;19:225–35.
- [76] Williams M, Carlin AM, Tyburski JG, Blocksom JM, Harvey EH, Steffes CP et al. Predictors of mortality in patients with traumatic diaphragmatic rupture and associated thoracic and/or abdominal injuries. Am Surg 2004; 70:157-62; discussion 162-163.
- [77] Sarna S, Kivioja A. Blunt rupture of the diaphragm. A retrospective analysis of 41 patients. Ann Chir Gynaecol 1995;84:261-5.
- [78] Rossbach MM, Johnson SB, Gomez MA, Sako EY, Miller OL, Calhoon JH. Management of major tracheobronchial injuries: a 28-year experience. Ann Thorac Surg 1998;65:182-6.
- [79] Gomez-Caro A, Ausin P, Moradiellos FJ, Diaz-Hellin V, Larru E, Perez JA et al. Role of conservative medical management of tracheobronchial injuries. J Trauma 2006;61:1426-35.
- [80] Gabor S, Renner H, Pinter H, Sankin O, Maier A, Tomaselli F et al. Indications for surgery in tracheobronchial ruptures. Eur J Cardiothorac Surg 2001;20:399-404.