Case Scenario: Amniotic Fluid Embolism

Laura S. Dean, M.D.,* Raford P. Rogers III, M.D.,† Russell A. Harley, M.D.,‡ David D. Hood, M.D.§

MNIOTIC fluid embolism (AFE) is a rare but poten-🔼 tially catastrophic obstetric emergency. Despite earlier recognition and aggressive treatment, morbidity and mortality rates remain high. An estimated 5-15% of all maternal deaths in Western countries are due to AFE.¹ Recent retrospective reviews of population-based hospital databases in Canada² and the United States³ found AFE incidences of 6.1-7.7 cases per 100,000 births. The United States cohort used data from the Healthcare Cost and Utilization Project-Nationwide Inpatient Sample from 1998 to 2003, which included all hospital admissions in the United States. The Canadian database included three million hospital deliveries from 1991 to 2002. The only prospective study also included data from three million deliveries in the United Kingdom and reported an incidence of 2.0 per 100,000 births.⁴ This cohort used the United Kingdom Obstetric Surveillance System to identify women with AFE from 2005 to 2009.

Early studies revealed <u>mortality</u> rates as high as 61-86%, but more recent estimates suggest a case fatality of <u>13–</u> <u>26%</u>.^{3–5} This <u>decrease</u> in risk for maternal mortality from AFE may be the result of previous diagnosis and better resuscitative care as well as changes to case inclusion criteria. <u>Fetal</u>

Received from the Department of Anesthesiology, Section of Obstetric Anesthesia, Wake Forest School of Medicine, Winston-Salem, North Carolina. Submitted for publication May 31, 2011. Accepted for publication August 19, 2011. Support was provided solely from institutional and/or departmental sources. Figure 1 and tables 1–3 were prepared by Annemarie B. Johnson, C.M.I., Medical Illustrator, Wake Forest School of Medicine Creative Communications, Wake Forest Baptist Medical Center, Winston-Salem, North Carolina.

Address correspondence to Dr. Dean: Department of Anesthesiology, Section of Obstetric Anesthesia, Wake Forest School of Medicine, Forsyth Medical Center, 3333 Silas Creek Parkway, Winston-Salem, North Carolina 27103. Idean@wfubmc.edu. This article may be accessed for personal use at no charge through the Journal Web site, www.anesthesiology.org.

Copyright © 2011, the American Society of Anesthesiologists, Inc. Lippincott Williams & Wilkins. Anesthesiology 2012; 116:186-92

outcome remains poor if AFE occurs before delivery, with a neonatal mortality rate approximately 10%.^{6–8} First reported by Meyer in 1926,⁹ and then later identified as a syndrome in 1941 by Steiner and Lushbaugh,¹⁰ AFE has historically been a postmortem diagnosis; confirmed only at autopsy revealing epithelial squamous cells, lanugo hair, and fat from vernix or infantile mucin in the maternal pulmonary vasculature. More recent incidence data results from national registries in the United States and the United Kingdom, which used clinical entry criteria in laboring women or parturients undergoing cesarean section or dilation and evacuation of an intrauterine fetal demise. These criteria included acute maternal cardiovascular collapse with evidence of respiratory compromise and/or coagulopathy.^{3,4,8}

The pathophysiology of AFE is not completely understood. AFE most commonly occurs during labor, delivery, or the immediate postpartum period. However, it has been reported to occur up to 48 h postpartum.¹ Once thought to be the result of an actual embolic obstruction of the pulmonary vasculature by components of amniotic fluid, AFE might result from immune activation and present as an anaphylactoid process. AFE likely involves a spectrum of severity from a subclinical process to a catastrophic event. Early recognition and prompt and aggressive resuscitative efforts enhance the probability of maternal and neonatal survival.

Case Report

A 42-yr-old woman, at 38 weeks gestation of her fourth pregnancy (gravida 4, para 3) and obese (110 kg), experienced spontaneous onset of contractions. Her pregnancy was complicated by diet-controlled gestational diabetes and mild preeclampsia. Her platelet count on admission was 220,000/ ml. An epidural was requested for labor analgesia and was placed without incident. The initial dosing of the epidural included a 2-ml, 2% lidocaine subarachnoid test dose followed 5 min later by a 5-ml, 2% lidocaine intravenous test dose; both test doses were considered negative. An appropriate bilateral sensory and mild motor block developed and an infusion of 0.1% bupivacaine with fentanyl 2 mcg/ml was initiated at 10 ml/h, producing excellent labor analgesia. Approximately 1 h after epidural placement, thoracic dermatomal levels to cold were confirmed at the umbilicus and the

^{*} Assistant Professor, Department of Anesthesiology, Wake Forest School of Medicine, Winston-Salem, North Carolina. † Resident, Department of Pathology and Laboratory Medicine, Medical University of South Carolina, Charleston, South Carolina. ‡ Professor, Department of Pulmonary and Mediastinal Pathology, Armed Forces Institute of Pathology and Department of Pathology and Laboratory Medicine, Medical University of South Carolina. § Professor, Department of Anesthesiology, Wake Forest School of Medicine.

Copyright © by the American Society of Anesthesiologists. Unauthorized reproduction of this article is prohibited

patient had a moderate lower extremity motor block. Ultrasound examination by the obstetrician revealed a transverse lie and a fetus that was not engaged in the pelvis. Several attempts at external cephalic version were unsuccessful, and a cesarean section was scheduled. The patient was given two incremental doses of 5-ml, 3% 2-chloroprocaine. Immediately after the second epidural dose of 3% 2-chloroprocaine was administered, the patient experienced sudden shortness of breath and an "odd sensation on her forehead." Within seconds, she proceeded to have a grand mal seizure. Her airway was supported with oxygen by facemask, and seizure activity ceased within 20-30 s without pharmacologic intervention. Initial vital signs revealed a maternal pulse of 130 beats/min, blood pressure of 90/60 mmHg, and peripheral oxygen saturation of 95%. Fetal heart rate precipitously declined from a baseline of 140 to 80 beats/min. Approximately 5 min after the seizure resolved, the patient rapidly deteriorated to complete cardiovascular collapse. Advanced cardiac life support was initiated with chest compressions on a backboard with the maximum uterine displacement that could be obtained, and the patient's airway was secured with tracheal intubation. The patient received 1 mg atropine and 1 mg epinephrine intravenously, without improvement in vital signs. External chest compressions did not produce recognizable waveforms on the peripheral pulse oximetry screen and were judged to be inadequate. The decision was quickly made to perform bedside cesarean section. A 3,200-g male infant was delivered 5 min after maternal cardiac arrest. The infant had Apgar scores of 3 at 1 min and 5 at 5 min. Immediately after delivery, a maternal radial pulse became palpable and a blood pressure of 75/58 mmHg was obtained. The patient was rapidly transported to the nearby operating room, and general anesthesia was initiated with midazolam and fentanyl alone due to the hemodynamic instability. Nitrous oxide and sevoflurane were added to deepen the anesthetic as hemodynamics stabilized. A radial arterial line and a central venous line were placed upon the patient's arrival in the operating room. An epinephrine infusion starting at 5 mcg/min was titrated to produce blood pressures of approximately 90/50 mmHg. The initial arterial blood gas in the operating room on a fractional inspired oxygen tension (FIO₂) of 1.0 was pH 7.22, pCO₂ 35 mmHg, HCO₃ 16 mEq/l, and pO₂ 80 mmHg. Uterine atony developed within minutes after delivery and was treated with multiple doses of intramuscular methergine and intramyometrial prostaglandin F2- α in addition to crystalloid infusion with 40 units/l of oxytocin. Initial coagulation studies were abnormal with a prothrombin time of 20 s, an activated partial thromboplastin time of 80 s, platelets 112,000/ml, and fibrinogen 150 mg/dl. Resuscitation with crystalloid, colloid, and blood products continued while surgeons performed an urgent hysterectomy. The estimated surgical blood loss was 3,000 ml. The patient received eight units of packed erythrocytes, four units of fresh frozen plasma, two units of platelets, and four units of cryoprecipitate in the operating room. The patient Table 1. Differential Diagnosis for Seizure and/or Cardiovascular Collapse in the Obstetric Patient

• Drug reaction
Pulmonary aspirationARDS
Uterine rupture
 Bilateral pneumothorax
 Acute decompensation of valvular disease
• Peripartum cardiomyopathy
SepsisAmniotic fluid embolism

ARDS = acute respiratory distress syndrome.

was maintained on vasopressors, transferred to the intensive care unit, and intubated on an FIO2 of 1.0. She received an additional six units of packed erythrocytes, four units of fresh frozen plasma, two units of platelets, and four units of cryoprecipitate in the first 3 h in the intensive care unit, before her coagulation profile improved to near normal. The initial chest x-ray was compatible with pulmonary edema. Over the next 48 h, she was weaned from ventilator support, her coagulopathy resolved, and her cardiovascular status stabilized. The patient was discharged home 5 days after surgery with no apparent neurologic deficits.

Discussion

AFE remains a diagnosis of exclusion and should always be considered early in the course of clinical management of any obstetric emergency involving cardiovascular collapse. This patient developed new onset of seizure activity followed by almost immediate hemodynamic instability. Local anesthetic toxicity was our initial concern because of the temporal relationship of the injection and seizure activity. Intralipid therapy briefly was considered, but the total dose of chloroprocaine was thought to be well below maximum usage guidelines of 11 mg/kg and unlikely to cause sustained cardiovascular depression, particularly in the circumstance of a tested, well-functioning epidural. The self-limited nature of the seizure and the presumed rapid hydrolysis of chloroprocaine by plasma pseudocholinesterase further diminished the likelihood of local anesthetic toxicity. Several other diagnoses were considered in the differential (as shown in table 1).

Clinical Course of AFE

The presenting signs and symptoms of AFE involve many organ systems. Acute dyspnea or sudden agitation and anxiety are common premonitory symptoms. It is estimated that approximately 10-50% of patients with AFE present with seizures.^{1,4} Rapid decline in pulse oximetry values or sudden absence or decrease in end-tidal carbon dioxide may be apparent. Hemodynamic compromise quickly follows these

187

<u>Table 2</u>. Possible Presenting Signs and Symptoms of AFE

- Acute dyspnea and/or cyanosis
- Sudden tachycardia
- Hypotension
- Acute agitation, anxiety, or mental status changes
- Seizure
- Diffuse <u>coagulopathy</u>
- Sudden desaturation on pulse oximetry
- Loss of end tidal carbon dioxide in the intubated patient
- ST segment changes and right heart strain on ECG
- Fetal distress

AFE = amniotic fluid embolism; ECG = electrocardiogram.

prodromal signs. The <u>first</u> sign of AFE <u>may</u> be <u>acute fetal</u> <u>distress</u>. Table 2 shows possible signs/symptoms of AFE.

Three phases in the clinical course of AFE have been described. The first or immediate phase is often characterized by altered mental status, respiratory distress, peripheral oxygen desaturation, and hemodynamic collapse. The second phase involves coagulopathy and hemorrhage and occurs in an estimated 4-50% of patients with presumed AFE. Although older studies of AFE required either sudden, unresuscitatable maternal death or the subsequent development of disseminated intravascular coagulation (DIC) for inclusion in the AFE database, it is now recognized that DIC does not develop in all cases of AFE. Tissue injury and end-organ system failure comprise the last phase of AFE. Clinical findings will vary depending on the organ system(s) predominantly affected. Ventilation-perfusion mismatching as a result of pulmonary vascular constriction at the onset of AFE may explain sudden hypoxia and respiratory arrest.⁷ Pulmonary hypertension and right-heart strain/failure may be the result of physical amniotic fluid debris in the pulmonary vasculature or, perhaps more likely, result from circulating pulmonary vasoconstrictive mediators. The mechanisms for myocardial dysfunction that lead to early hypotension are multifactorial. Proposed explanations include myocardial failure in response to sudden pulmonary hypertension, a direct myocardial depressant effect of humoral mediators in amniotic fluid, deviation of the intraventricular septum due to right ventricular dilation, and/or ischemic myocardial injury from hypoxemia.^{11–13}

The etiology of <u>coagulopathy</u> is also thought to be multifactorial. Although there are many cases where <u>no</u> coagulopathy develops, there are also reports of coagulopathy and hemorrhage being the initial and <u>only</u> presenting sign of AFE. Patients with severe AFE will often develop abnormal coagulation within the <u>first few hours</u> of the inciting event. Whether the coagulopathy is primarily a <u>consumptive</u> process or due to <u>massive</u> fibrinolysis is <u>controversial</u>.^{1,14} The <u>intravascular entry</u> of <u>procoagulant</u> and <u>anticoagulant</u> factors of amniotic fluid may disrupt the coagulation balance of pregnancy. <u>Encephalopathy</u> associated with AFE is thought to be secondary to <u>hypoxia</u> and includes a spectrum of symp-

Table 3. <u>Clinical Associations</u> with Amniotic Fluid Embolism (AFE)

Maternal risk factors

- <u>Advanced</u> maternal <u>age</u>
- Preeclampsia/eclampsia
- Trauma
- Diabetes mellitus
- Neonatal risk factors
 - Intrauterine fetal demise
 - Fetal <u>distress</u>
 - Fetal macrosomia

Complications of pregnancy that have been linked to AFE

- Placenta previa
- Placental <u>abruption</u>
- Operative delivery
- Recent amniocentesis
- Meconium-stained amniotic fluid
- Uterine overdistension
- Chorioamnionitis
- Induction of labor
- Rupture of amniotic membranes
- <u>Uterine</u> rupture
- Cervical laceration
- Saline amnioinfusion
- Cell-salvaged blood transfusion

Multiple risk factors and clinical diagnoses have been associated with AFE but no clinical predictors have been clearly identified.

toms ranging from <u>altered</u> mental state to <u>seizures</u>. As many as <u>85% of AFE survivors</u> have been reported to have <u>residual</u> <u>neurologic</u> deficits, which account for much of the morbidity seen with these events.⁷

Risk Factors for AFE

AFE has been linked to multiple clinical associations. Underlying maternal and fetal conditions as well as factors related to complications of pregnancy have been associated with AFE, as shown in table 3. It should be noted that there are no clinical factors that are consistent predictors of AFE. However, there may be a strong association of AFE with cesarean section. In a recent prospective report from the United Kingdom, a 62% attributable risk associated with cesarean delivery and AFE is reported.⁴ In addition, for patients with AFE presenting after delivery, there is an eightfold increased risk during cesarean section compared with vaginal delivery. The fact that the rate of cesarean section in the United States is approximately twice that in the United Kingdom may partially explain the lower reported incidence of AFE in the United Kingdom study. Historically a contraindication in obstetrics due to the risk of AFE, cell-salvaged blood via modern filtration devices is now considered safe in patients at risk for hemorrhage or in whom allogeneic blood transfusion is contraindicated.¹⁵

Pathophysiology

There are two theories regarding the pathogenesis of AFE. The first historic idea is that a tumultuous labor, abnormal placentation, surgical trauma, or any other breach of the

barrier between maternal blood and amniotic fluid allows the forced entry of amniotic fluid into the systemic circulation and results in a physical obstruction of the pulmonary circulation. There must be a pressure gradient that favors transfer of fluid from the uterus into the systemic circulation. There is, however, evidence refuting this theory. Radiologic studies have not shown amniotic debris obstructing pulmonary vessels. In addition, fetal squamous cells are not consistently found on autopsy in patients with presumed AFE, and animal models of AFE have not shown pulmonary vascular obstruction by amniotic debris.^{1,11,16}

The second and increasingly favored hypothesis suggests that entry of amniotic fluid into the maternal circulation activates inflammatory mediators, causing a humoral or immunologic response.¹⁷ AFE has even been labeled the "anaphylactoid syndrome of pregnancy."7,16,18,19 This theory is supported by the fact that amniotic fluid contains vasoactive and procoagulant products including platelet-activating factor, cytokines, bradykinin, thromboxane, leukotrienes, and arachidonic acid. Concentrations of tissue factor and tissue factor pathway inhibitor, which trigger intravascular coagulation, are higher in amniotic fluid than in maternal serum.²⁰ It is speculated that maternal plasma endothelin concentrations are increased by entry of amniotic fluid into the systemic vasculature. Endothelin acts as a bronchoconstrictor as well as a pulmonary and coronary vasoconstrictor, which may contribute to respiratory and cardiovascular collapse.¹⁹

The direct procoagulant property of amniotic fluid may explain the prevalence of DIC in AFE. An alternative explanation for DIC is an immune-mediated response producing complement activation. Interestingly, an allergic history is common in women with AFE. As many as 41% of AFE patients in the national registry had a history of atopy or drug allergy.⁷ Complement activation with markedly decreased C3 and C4 concentrations has been convincingly shown in patients with AFE compared with postpartum control patients.^{17,21} Fetal antigens may react with membrane-bound immunoglobulin E on mast cells, causing release of histamine and tryptase. Both complement activation and mast cell degranulation support an immunologic mechanism.

Diagnosis of AFE

The diagnosis of amniotic fluid embolism continues to be one of exclusion in women who present with suggestive clinical criteria. The criteria used for inclusion in the national registries in the United Kingdom and the United States guide diagnosis. In the absence of other medical explanations, the peripartum patient who has any <u>combination</u> of acute <u>hemodynamic collapse</u>, <u>respiratory distress/hypoxia</u>, <u>DIC</u>, and/or <u>mental</u> status changes should be <u>considered</u> to <u>possibly</u> have AFE.

Initial diagnostic evaluation should include continuous pulse oximetry and arterial blood gas measurements to determine degree of hypoxemia. Serial complete blood counts and coagulations studies should be sent to follow trends and de-

tect early coagulopathy. Increased serum tryptase and urinary histamine concentrations as well as significantly lower complement concentrations suggest an anaphylactoid process, but it has not yet been clearly shown that these are clinically relevant diagnostic markers during an acute event.7,17,22 More studies are also needed to determine the utility of both monoclonal TKH-2 antibodies and zinc coproporphryin as rapid diagnostic markers.^{23,24} Current studies of biochemical markers are thought to be flawed when the diagnosis of AFE is not based on strict clinical criteria.¹⁶ Bedside transesophageal echocardiography may aid early diagnosis by showing acute pulmonary vasoconstriction, right ventricular dilation, and a collapsed left ventricle with leftward deviation of the intraventricular septum.^{12,13,25,26} However, rapid access to transesophageal echocardiography is probably not available in many obstetric units. Supportive therapy as indicated by clinical circumstance is always the most important intervention and should supersede diagnostic studies. Attempts at obtaining blood or fluid samples for unvalidated diagnostic purposes should never interfere with resuscitation. Unfortunately, we do not currently have a good tool for reliable diagnosis of AFE. We must rely on severe clinical symptoms and exclusion of other clinical explanations and as a result, many subclinical presentations of AFE may be unappreciated. However, in cases of maternal death after suspected AFE, postmortem histopathologic and histochemical analysis may further support the clinical diagnosis of AFE.

Postmortem Pathology

Histopathologic evidence of fetal cells and/or amniotic fluid elements aspirated from a pulmonary artery catheter was historically thought to be pathognomonic of AFE. However, the mere presence of fetal squamous cells in the pulmonary circulation is not necessarily diagnostic for AFE, as some squamous cells have been found in the pulmonary circulation of pregnant women without the diagnosis of AFE.^{27–29} The clinical presentation in combination with a lack of other explanations for the maternal cardiovascular collapse is always of paramount importance for diagnosing AFE. Nonetheless, postmortem findings may support the clinical diagnosis of AFE.

In AFE, the lungs at autopsy often show <u>pulmonary</u> edema with foci of atelectasis and hyperinflation. Thrombi and amniotic debris are <u>not</u> grossly visible. Microscopically, pulmonary edema ranges from minimal to severe, and resuscitative efforts may artificially accentuate the edema. Alveolitis is apparent with evidence of alveolar damage including interstitial edema, swelling of endothelium, congestion of capillaries, and a small influx of alveolar macrophages. Neutrophilic alveolitis can be impressive, reminiscent of sepsis or antigen-antibody complex disease. Unlike these entities, <u>alveolar hemorrhage</u> is <u>not</u> generally a feature. Naked megakaryocytic nuclei may be found in capillaries, and platelet thrombi as well as looser collections of platelets may be found in small vessels. The elements of amniotic fluid (squamous

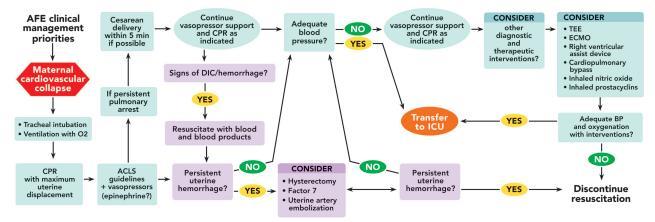

Fig. 1. Flow chart depicting clinical management priorities for amniotic fluid embolism. ACLS = advanced cardiac life support; AFE = amniotic fluid embolism; BP = blood pressure; CPR = cardiopulmonary resuscitation; DIC = disseminated intravascular coagulation; ECMO = extracorporeal membrane oxygenation; ICU = intensive care unit; TEE = transesophageal echocardiography.

cells, mucin, lipid from vernix caseosa, and lanugo hairs) may be seen individually or admixed, usually in small arteries. The neutrophilic response appears focused on the foreign material to a degree, but not entirely. Lanugo hairs are birefringent and can be brought out by examination with polarized light. Microscopically, amniotic fluid debris may be found in other organs.^{30–32} Hankins *et al.* showed that much of observable histopathology in experimental AFE depends on the amount of embolic solid material rather than fluid.³³ Because consumptive coagulopathy is common in advanced stages of AFE, fibrin microthrombi can often be found in a number of organs, including renal glomeruli. Frozen section immunofluorescence of lung, heart, kidney, and brain for immunoglobulins, fibrin, and complement could improve our understanding of AFE. This has not been done in the past but should be considered in future autopsies.

Management of AFE

The initial management of amniotic fluid embolism relies on early suspicion and early aggressive hemodynamic support. Oxygenation, circulatory support, and correction of coagulopathy continue to be the mainstays of therapy. Left uterine displacement is crucial in resuscitation efforts if the fetus remains in utero. As demonstrated in this case, cardiopulmonary resuscitation may be ineffective despite uterine displacement. It has been reported that immediate cesarean section will improve neonatal neurologic recovery and overall maternal outcome if performed within 5 min of maternal cardiovascular arrest.³⁴ Maternal resuscitative efforts are also enhanced by relief of aortocaval compression at delivery. Central venous access for fluid and blood product resuscitation is warranted if coagulopathy does not preclude this intervention. Transesophageal echocardiography may guide volume resuscitation and vasopressor therapy and aid in the diagnosis and treatment of cardiovascular pathology.¹³ More invasive approaches to resuscitation have been reported, including exchange transfusion, extracorporeal membrane oxygenation, cardiopulmonary bypass, a right ventricular assist device, and <u>uterine artery embolization</u>.^{35–37} The practicality of these interventions may very well depend on the resources available in individual institutions. <u>Hysterectomy may be</u> required in patients with <u>persistent</u> uterine <u>hemorrhage</u> to control blood loss. Recombinant factor VII has also been described as a treatment for hemorrhage occurring with AFE, but should be used with <u>caution</u> because a recent review of case reports has suggested worsened outcomes.²² Both <u>aerosolized prostacyclin and inhaled NO</u> act as direct pulmonary vasodilators, and have been <u>successfully</u> used to treat the acute pulmonary vasoconstriction of AFE.^{38,39} Figure 1 provides a schematic flow diagram for possible AFE management.

Conclusion/Knowledge Gap

Our understanding of the pathogenesis and diagnosis of AFE is rudimentary. The pathophysiologic mechanisms responsible for this catastrophic process require further elucidation. The clinical diagnosis remains one of exclusion in combination with management of the presenting clinical symptoms.

Two probable pathophysiologic mechanisms are likely and not necessarily mutually exclusive. There is a possible role of classic immunoglobulin E-mediated anaphylaxis. Further investigation with immunofluorescence for immunoglobulin E in the lung might support this mechanism. If the immune system is a primary factor in AFE, then complement-mediated, nonimmunoglobulin E release of histamine and other mediators would be involved. Acute serum markers for an immunologic response in suspected AFE are being investigated. Possible serum markers include complement, tryptase, histamine, and fetal antigen concentrations. Until case report-based markers are validated, these tools are primarily of academic interest in the pursuit of understanding the pathogenesis of AFE. Without a reliable diagnostic tool, some subclinical AFE events are undoubtedly missed.

Assuming AFE is an immunologic response to the fetus, why is the development of AFE rare in parturients? And how should a survivor of AFE be counseled with respect to her

AFE risk with subsequent pregnancies? Interestingly, there have been multiple case reports of uncomplicated deliveries in women who had previous AFE,^{40,41} suggesting that each fetus may be antigenically different, leading to varied qualitatively abnormal amniotic fluid and engendering different maternal immunologic responses. To our knowledge, there has not been a case report of recurrent AFE in a subsequent pregnancy.

Despite our lack of understanding of the pathophysiologic processes of AFE, it is very clear that early and aggressive management (including immediate cesarean section) of patients with clinically suspected AFE enhances both fetal and maternal resuscitation and improves survival. It is important to always consider AFE in the differential diagnosis of sudden maternal cardiopulmonary instability and remember that the lack of development of DIC and hemorrhage does not exclude the diagnosis of AFE.

References

- 1. Conde-Agudelo A, Romero R: Amniotic fluid embolism: An evidence-based review. Am J Obstet Gynecol 2009; 201: 445-13
- 2. Kramer MS, Rouleau J, Baskett TF, Joseph KS, Maternal Health Study Group of the Canadian Perinatal Surveillance System: Amniotic-fluid embolism and medical induction of labour: A retrospective, population-based cohort study. Lancet 2006; 368:1444-8
- Abenhaim HA, Azoulay L, Kramer MS, Leduc L: Incidence and risk factors of amniotic fluid embolisms: A population-based study on 3 million births in the United States. Am J Obstet Gynecol 2008; 199:49-8
- Knight M, Tuffnell D, Brocklehurst P, Spark P, Kurinczuk JJ, UK Obstetric Surveillance System: Incidence and risk factors for amniotic-fluid embolism. Obstet Gynecol 2010; 115: 910-7
- Gei AF, Vadhera RB, Hankins GD: Embolism during pregnancy: Thrombus, air, and amniotic fluid. Anesthesiol Clin North America 2003; 21:165-82
- Tuffnell DJ: United kingdom amniotic fluid embolism register. BJOG 2005; 112:1625-9
- Clark SL, Hankins GD, Dudley DA, Dildy GA, Porter TF: Amniotic fluid embolism: Analysis of the national registry. Am J Obstet Gynecol 1995; 172:1158-67, discussion 1167-9
- 8. Tuffnell D, Knight M, Plaat F: Amniotic fluid embolism: An update. Anaesthesia 2011; 66:3-6
- 9. Meyer JR: Embolia pulmonar amnio caseosa. Bra Med 1926; 2:301-3
- Steiner PE, Lushbaugh CC: Landmark article, Oct. 1941: Maternal pulmonary embolism by amniotic fluid as a cause of obstetric shock and unexpected deaths in obstetrics. By Paul E. Steiner and C. C. Lushbaugh. JAMA 1986; 255:2187-203
- O'Shea A, Eappen S: Amniotic fluid embolism. Int Anesthesiol Clin 2007; 45:17-28
- 12. Stanten RD, Iverson LI, Daugharty TM, Lovett SM, Terry C, Blumenstock E: Amniotic fluid embolism causing catastrophic pulmonary vasoconstriction: Diagnosis by transesophageal echocardiogram and treatment by cardiopulmonary bypass. Obstet Gynecol 2003; 102:496-8
- 13. James CF, Feinglass NG, Menke DM, Grinton SF, Papadimos TJ: Massive amniotic fluid embolism: Diagnosis aided by emergency transesophageal echocardiography. Int J Obstet Anesth 2004; 13:279-83
- 14. Awad IT, Shorten GD: Amniotic fluid embolism and isolated

coagulopathy: Atypical presentation of amniotic fluid embolism. Eur J Anaesthesiol 2001; 18:410-3

- Liumbruno GM, Liumbruno C, Rafanelli D: Intraoperative cell salvage in obstetrics: Is it a real therapeutic option? Transfusion 2011; 1-13
- Clark SL: Amniotic fluid embolism. Clin Obstet Gynecol 2010; 53:322-8
- Benson MD: A hypothesis regarding complement activation and amniotic fluid embolism. Med Hypotheses 2007; 68: 1019-25
- Peitsidou A, Peitsidis P, Tsekoura V, Spathi A, Tzaneti A, Samanta E, Siampalioti G, Kioses E: Amniotic fluid embolism managed with success during labour: Report of a severe clinical case and review of literature. Arch Gynecol Obstet 2008; 277:271-5
- Christiansen LR, Collins KA: Pregnancy-associated deaths: A 15-year retrospective study and overall review of maternal pathophysiology. Am J Forensic Med Pathol 2006; 27:11–9
- Tuffnell DJ: Amniotic fluid embolism. Curr Opin Obstet Gynecol 2003; 15:119-22
- Benson MD, Kobayashi H, Silver RK, Oi H, Greenberger PA, Terao T: Immunologic studies in presumed amniotic fluid embolism. Obstet Gynecol 2001; 97:510-4
- Leighton BL, Wall MH, Lockhart EM, Phillips LE, Zatta AJ: <u>Use of recombinant factor VIIa in patients with amniotic fluid embolism: A systematic review of case reports. ANESTHESIOLOGY 2011</u>; 115:1-8
- 23. Kanayama N, Yamazaki T, Naruse H, Sumimoto K, Horiuchi K, Terao T: Determining zinc coproporphyrin in maternal plasma: A new method for diagnosing amniotic fluid embolism. Clin Chem 1992; 38:526-9
- Kobayashi H, Ooi H, Hayakawa H, Arai T, Matsuda Y, Gotoh K, Tarao T: Histological diagnosis of amniotic fluid embolism by monoclonal antibody TKH-2 that recognizes NeuAc alpha 2–6GalNAc epitope. Hum Pathol 1997; 28:428-33
- Saad A, El-Husseini N, Nader GA, Gharzuddine W: Echocardiographically detected mass "in transit" in early amniotic fluid embolism. Eur J Echocardiogr 2006; 7:332-5
- Shechtman M, Ziser A, Markovits R, Rozenberg B: Amniotic fluid embolism: Early findings of transesophageal echocardiography. Anesth Analg 1999; 89:1456-8
- Clark SL, Pavlova Z, Greenspoon J, Horenstein J, Phelan JP: Squamous cells in the maternal pulmonary circulation. Am J Obstet Gynecol 1986; 154:104-6
- Giampaolo C, Schneider V, Kowalski BH, Bellaver LA: The cytologic diagnosis of amniotic fluid embolism: A critical reappraisal. Diagn Cytopathol 1987; 3:126-8
- 29. Kuhlman K, Hidvegi D, Tamura RK, Depp R: Is amniotic fluid material in the central circulation of peripartum patients pathologic? Am J Perinatol 1985; 2:295-9
- Peterson EP, Taylor HB: Amniotic fluid embolism: An analysis of 40 cases. Obstet Gynecol. 1970; 35:787-93
- 31. Cheung AN, Luk SC: The importance of extensive sampling and examination of cervix in suspected cases of amniotic fluid embolism. Arch Gynecol Obstet 1994; 255:101-5
- Lau G, Chui PP: Amniotic fluid embolism: A review of 10 fatal cases. Singapore Med J 1994; 35:180-3
- 33. Hankins GD, Snyder R, Dinh T, Van Hook J, Clark S, Vandelan A: Documentation of amniotic fluid embolism *via* lung histopathology. Fact or fiction? J Reprod Med 2002; 47:1021-4
- 34. Stehr SN, Liebich I, Kamin G, Koch T, Litz RJ: Closing the gap between decision and delivery-amniotic fluid embolism with severe cardiopulmonary and haemostatic complications with a good outcome. Resuscitation 2007; 74:377-81
- Lim Y, Loo CC, Chia V, Fun W: Recombinant factor VIIa after amniotic fluid embolism and disseminated intravascular coagulopathy. Int J Gynaecol Obstet 2004; 87:178-9
- 36. Firstenberg MS, Abel E, Blais D, Turner K, Halim-Armanios M,

Dimitrova G, Cohn D, Samuels P: Temporary extracorporeal circulatory support and pulmonary embolectomy for catastrophic amniotic fluid embolism. Heart Surg Forum 2011; 14:E157-59

- 37. Nagarsheth NP, Pinney S, Bassily-Marcus A, Anyanwu A, Friedman L, Beilin Y: Successful placement of a right ventricular assist device for treatment of a presumed amniotic fluid embolism. Anesth Analg 2008; 107:962-4
- Bastien JL, Graves JR, Bailey S: Atypical presentation of amniotic fluid embolism. Anesth Analg 1998; 87:124-6
- McDonnell NJ, Chan BO, Frengley RW: Rapid reversal of critical haemodynamic compromise with nitric oxide in a parturient with amniotic fluid embolism. Int J Obstet Anesth 2007; 16:269-73
- 40. Clark SL: Successful pregnancy outcomes after amniotic fluid embolism. Am J Obstet Gynecol 1992; 167:511-2
- Stiller RJ, Siddiqui D, Laifer SA, Tiakowski RL, Whetham JC: Successful pregnancy after suspected anaphylactoid syndrome of pregnancy (amniotic fluid embolus): A case report. J Reprod Med 2000; 45:1007-9

192