

## Intracranial Venous Thrombosis in the Parturient

Ellen M. Lockhart, M.D.,\* Curtis L. Baysinger, M.D.†

**CME** This article has been selected for the ANESTHESIOLOGY CME Program. After reading the article, go to <http://www.asahq.org/journal-cme> to take the test and apply for Category 1 credit. Complete instructions may be found in the CME section at the back of this issue.

**Intracranial venous thrombosis is a rare but potentially fatal complication of pregnancy and the postpartum period. The presenting symptoms can mimic those of a postdural puncture headache and are easily misdiagnosed, especially in a parturient who has undergone regional anesthesia. The incidence of 10–20 per 100,000 is likely higher than reported. The etiology, clinical presentation and course, risk factors, management, and relation of intracranial venous thrombosis to pregnancy are presented. Published case reports and series of intracranial venous thrombosis that have either occurred during the puerperium or involved women of childbearing age after dural puncture are summarized. Finally, the diagnosis and management of intracranial venous thrombosis in parturients, focusing on parturients who have undergone regional anesthesia, is discussed. When intracranial venous thrombosis occurs in a parturient after regional anesthesia, it is often treated as a postdural puncture headache.**

INTRACRANIAL venous thrombosis (ICVT) is a rare but potentially fatal complication of pregnancy. The headache symptoms of this disorder often mimic those of post-dural puncture headache (PDPH).<sup>1-3</sup> This often leads to misdiagnosis after regional anesthesia performed for vaginal delivery or cesarean delivery and epidural blood patch (EBP) placement in the presence of intracranial pathology. We review the incidence, presentation, and clinical course of ICVT in general terms and then specifically as it relates to pregnancy. We then focus on clinical aspects of ICVT that may help to differentiate it from PDPH.

### Incidence

When first described, peripartum ICVT was thought to be very rare and uniformly fatal,<sup>4</sup> but it is now recog-

nized to occur uncommonly, with a relatively good prognosis when treated.<sup>5</sup> Case series from North America and Western Europe report an average of 10–20 cases per 100,000 deliveries,<sup>6,7</sup> with a range of 2–60 per 100,000 deliveries. The reported incidence is much higher in developing countries. One review of 135 cases from India<sup>8</sup> reports an average incidence of 450 per 100,000 deliveries. Mas and Lamy<sup>9</sup> postulate that puerperal infection and dehydration contribute to the higher frequency of the disorder in developing countries. It is difficult to ascertain the true incidence because of its widely varying presentation and the need for neuroimaging or post-mortem examination to confirm a diagnosis. It is likely that peripartum ICVT is underdiagnosed and has a higher incidence than reported.

### Presentation and Clinical Course

Intracranial venous thrombosis presents with a wide and remarkably varying scope of nonspecific symptoms. Headache is the most frequent symptom and can simulate PDPH, subarachnoid hemorrhage, or migraine headache.<sup>10</sup> ICVT is more common in women in the 20- to 35-yr age group,<sup>11</sup> and there seems to be no racial predilection.<sup>12</sup> Symptoms may include a constant or positional headache, dizziness, nausea, vomiting, blurred vision, lateralizing neurologic signs, lethargy, seizures, and coma. The specific presentation depends on the location and extent of thrombosis, the degree of venous collateral circulation around the thrombosis, and the presence of associated cortical lesions.<sup>13</sup> An isolated cortical vein thrombosis may create focal symptoms of motor and sensory deficit, whereas extensive thrombus in a large sinus will lead to more generalized symptoms such as headache, signs of increased intracranial pressure, seizures, or coma.<sup>14</sup> In addition, symptoms may fluctuate as thrombosis and fibrinolysis occur simultaneously, leading to fluctuations in surrounding blood flow and intracranial pressure. In the nonpregnant patient, the onset may be subacute or protracted; however, it is usually acute in onset during pregnancy and most often occurs postpartum.<sup>13</sup>

Neuroimaging is required to confirm the diagnosis of ICVT. Computed tomography will be diagnostic in only one third of cases.<sup>10</sup> Magnetic resonance imaging (MRI) with associated venography has become the standard for diagnosis of ICVT.

\* Assistant Professor of Anesthesiology, † Associate Professor of Anesthesiology.

Received from the Department of Anesthesiology, Vanderbilt University Medical Center, Nashville, Tennessee. Submitted for publication January 25, 2007. Accepted for publication May 16, 2007. Support was provided solely from institutional and/or departmental sources.

Address correspondence to Dr. Lockhart: 4202 Vanderbilt University Hospital, 1211 22nd Avenue South, Nashville, Tennessee 37232-7580. [ellen.lockhart@vanderbilt.edu](mailto:ellen.lockhart@vanderbilt.edu). This article may be accessed for personal use at no charge through the Journal Web site, [www.anesthesiology.org](http://www.anesthesiology.org).

The treatment of ICVT is primarily supportive, although endovascular thrombolysis and surgical thrombectomy are considered in severe cases.<sup>15,16</sup> Anticoagulation seems to be the treatment of choice worldwide, but the indications for its use remain somewhat controversial, given that approximately 50% of cases are associated with hemorrhagic cerebral infarcts.<sup>17</sup> In a study that a combined a retrospective review of 102 patients (with and without hemorrhagic infarction), both anticoagulated and not, and a prospective randomized trial of anticoagulation in 20 patients (all without hemorrhagic infarction), Einhaupl *et al.*<sup>18</sup> demonstrated a reduction in mortality and improved neurologic recovery in anticoagulated patients regardless of the presence of cerebral hemorrhage. An additional prospective, double-blind, randomized, multicenter trial of low-molecular-weight heparin *versus* placebo in 59 patients demonstrated a trend toward better outcomes when anticoagulants were used.<sup>17</sup> Canhao *et al.*<sup>19</sup> recommend anticoagulation only in presence of factors associated with poor prognosis.

The clinical course of ICVT is unpredictable, and often the clinical picture worsens after diagnosis. Alterations in consciousness, coma, and intracranial hemorrhage are strong predictors for poor outcome.<sup>14</sup> To look for specific causes and predictors of death, Canhao *et al.*<sup>19</sup> noted that reported mortality rates from ICVT in the general population varied from 4% to 33% and performed a multinational, prospective, observational study of 624 patients during a 3-yr period. The overall death rates were 4.3% in the acute phase and 3.4% within 30 days after symptom onset. Independent predictors for death were coma, right intercerebral hemorrhage, mental disturbance, deep cerebral vein thrombosis, and posterior fossa lesions. Worsening of previous or new onset focal deficits also increased the risk of death. Given the wide range of clinical presentation, delays in diagnosis are common. Although there seems to be no convincing evidence in the general population that delay in diagnosis or treatment influences clinical outcome,<sup>20</sup> patients with symptoms suggestive of more progressive disease or poor outcome must be identified early so that appropriate therapy can be instituted.

### ICVT and Pregnancy

It is widely accepted that the rate of ICVT in parturients is higher than in the general population<sup>21-23</sup> and accounts for 34% of cases of all ICVTs in data reported from individual medical centers.<sup>24</sup> Cantu and Barinagarmenteria<sup>13</sup> noted a ratio of 1.5:1 pregnant to nonpregnant women in their retrospective review of 113 women over 20 yr. Intracranial venous congestion and damage to vessel endothelium, thought to occur secondary to labor and maternal expulsive efforts in combination with

the increased hypercoagulability that occurs postpartum,<sup>25</sup> may contribute to the increased risk after delivery. Thrombophilias such as protein C and S deficiency/resistance and MTHFR/C677T variants, as well as oral contraceptive and hormone use, are other risk factors for ICVT.<sup>24</sup>

Cantu and Barinagarmenteria<sup>13</sup> retrospectively reviewed 113 cases of CVT in women of childbearing age seen at their institution in Mexico City from 1973 to 1993. Sixty-seven cases of documented pregnancy-associated ICVT (group 1) were compared with 46 cases that were unrelated to pregnancy (group 2). Of the patients in group 1, 34% occurred during the first week after delivery, and 59% occurred during weeks 2 and 3. Sixty-four percent of the patients in group 1 were multiparous, 54% were from low-socioeconomic backgrounds, and 31% had home deliveries with inadequate prenatal care. Only 3 of the 67 patients in group 1 had risk factor for ICVT other than being in the peripartum period. Peripartum patients (group 1) more often had an acute (<48 h) onset, had a more progressive course but a quicker resolution of symptoms, were more likely to have an additional extraneural thrombosis, had much better outcomes, and had a lower mortality rate (9.7% *vs.* 32.6%).

For women with a previously diagnosed ICVT, counseling and management of subsequent pregnancies are a concern. In one retrospective review, Mehraein *et al.*<sup>26</sup> identified 30 women with a previous diagnosis of peripartum ICVT to determine the incidence of recurrence of ICVT during subsequent pregnancies. Twenty-two pregnancies occurred in 14 women during the 10-yr follow-up period, 19 children were born, and the mean interval between ICVT and the subsequent pregnancy was 5.3 yr. Low-dose heparin was given during 5 pregnancies, none during the remaining 14. There were no recurrences of ICVT, and no extracranial thrombotic complications were noted. In a similar study, Lamy *et al.*<sup>27</sup> noted no recurrences in the 68 cases reviewed. These and other published reports suggest that systemic heparin treatment for ICVT prevention during repeat pregnancy is not warranted unless there are other identified risk factors.<sup>28</sup> One may consider prophylactic anticoagulation during the immediate postpartum period because this is a time of greater relative risk.<sup>28</sup>

Traumatic injury to the dura is thought by some to be a risk factor for ICVT,<sup>6</sup> although others state that dural puncture with an epidural or spinal needle constitutes an injury insufficient to increase the risk for ICVT.<sup>29</sup> Aidi *et al.*<sup>30</sup> and Pannullo *et al.*<sup>31</sup> theorize that venous dilatation and stasis, shown in MRI studies of patients who have intracranial hypotension, increase the risk of ICVT in patients with low cerebrospinal fluid (CSF) pressure. They also suggest that the positional headache due to CSF leak after dural puncture becomes nonpositional when thrombosis leads to decreased CSF absorption and

**Table 1. Intracranial Venous Thrombosis: Risk Factors, Presentation, and Initial Management**

Reference	Age, yr	Risk Factors for ICVT	Risk for Dural Puncture	Onset of Positional HA	Onset of Nonpositional HA	EBP	Relief
Chisholm and Campbell <sup>42</sup>	29	PP	None	4 wk PP	NA	×1	4–5 h
Ravindran <i>et al.</i> <sup>43</sup>	18	PP	Uneventful epidural	3 days	10 days	×2	2 h, none
Stocks <i>et al.</i> <sup>2</sup>	20		DP with epidural	1 days	5 days	×2	1 day, 2 days
Karci <i>et al.</i> <sup>44</sup>	34	PP	CSE 27-gauge	Unclear	3 days	No	—
Younker <i>et al.</i> <sup>45</sup>	20	PP	DP × 2 with 17-gauge Tuohy	Hours	5 days	×1	Partial
Said and Casey <sup>46</sup>	21	PP	DP with epidural	1 days	1.5 days	×2	Few hours × 2
Barrett and Alves <sup>47</sup>	18	PP	Multiple epidural attempts	1 days	8 days	×1	None
Borum <i>et al.</i> <sup>32</sup>	22	PP	DP 17-gauge Tuohy	Hours	5 days	×2	None, 48 h
Todorov <i>et al.</i> <sup>48</sup>	23	PP, protein S def.	Uneventful epidural	Hours	4 days	No	—
Gerwicz <sup>1</sup>	25	PP	25-gauge SAB	1 days	2 days	×1	Partial
Gerwicz <sup>1</sup>	29	PP	Multiple epidural attempts	1 days	2 days	×1	Partial
Siegle <i>et al.</i> <sup>29</sup>	29	PP	25-gauge SAB	2 days	4 days	No	—
Hubbert <sup>49</sup>	31	PP	Uneventful LEA × 2	1 days	None	No	—
Case 1	31	DVT/PE, PP	CSE 27-gauge	2 days	None	×1	Partial
Case 2	21	PP	Uneventful LEA	1 days	None	×1	Partial
Case 3	23	PP	Uneventful LEA	1 days	?	No	—
Aidi <i>et al.</i> <sup>30</sup>	30	MS, IV steroids	Diagnostic LP	1 days	3 days	×1	Partial
Aidi <i>et al.</i> <sup>30</sup>	36	MS, IV steroids	Diagnostic LP	1 days	3 days	No	—
Wilder-Smith <i>et al.</i> <sup>24</sup>	30	None	Uneventful LEA	1 days	2 days	No	—
Wilder-Smith <i>et al.</i> <sup>24</sup>	26	None	Diagnostic LP	4 days	6 days	No	—
Wilder-Smith <i>et al.</i> <sup>24</sup>	46	None	Lumbar myelography	2 days	?	No	—

Shaded area = cases not associated with pregnancy.

CSE = combined spinal–epidural; DP = dural puncture; DVT = deep vein thrombosis; EBP = epidural blood patch; HA = headache; ICVT = intracranial venous thrombosis; IV = intravenous; LEA = lumbar epidural anesthesia; LP = lumbar puncture; MS = multiple sclerosis; NA = not applicable; PP = postpartum; PE = pulmonary embolism; SAB = subarachnoid block.

increased CSF pressure. One retrospective review of ICVT notes that dural puncture is a risk factor in 8% of ICVT cases.<sup>20</sup>

We identified 13 published case reports of ICVT after regional anesthesia in parturients. Cases 1–3 represent previously unpublished cases that occurred at our institution. All cases are summarized in tables 1 and 2. Of the 16 pregnancy-related cases, all of the patients were noted to have a positional headache, 10 of which occurred on the first postpartum day, with a range of 1 day to 4 weeks. In 4 of the cases, the headache did not lose its positional character, although symptoms were progressive. Eleven of the 16 pregnant patients received an autologous EBP, and 4 of those had a second blood patch. Nine patients were anticoagulated after diagnosis, 13 had full recovery, and 2 had residual lower extremity weakness.

Five cases of ICVT after dural puncture in nonpregnant women of childbearing age are also summarized so as to include all case reports of ICVT in association with

demonstrated or potential dural puncture in women of child bearing age. Four occurred after diagnostic lumbar puncture, and another occurred after an uneventful lumbar epidural anesthetic placed for knee surgery. All of these presented with a positional headache, three on the first day, with a range of 1–4 days. Only one of the nonpregnant patients received an EBP. All five of these were anticoagulated, and there was one death.

## Discussion

Reported cases of ICVT after regional anesthesia in parturients are rare; however, the clinician faces a common diagnostic dilemma when presented with a positional headache after regional anesthesia in a postpartum patient. ICVT occurs most commonly postpartum. This is also the time period when it can easily be misdiagnosed as a PDPH in a patient after regional anesthesia. The management options are quite different because ICVT may require anticoagulation and PDPH may require

**Table 2. Intracranial Venous Thrombosis: Diagnosis, Treatment, and Recovery**

Reference	CT Scan	MRI	Other Symptoms of ICVT	ICVT Site	Anticoagulation	Recovery
Chisholm and Campbell <sup>42</sup>	Neg	Pos	No	Superior sagittal	Yes	Full
Ravindran <i>et al.</i> <sup>43</sup>	Neg	Pos	Lethargy, seizures, change in HA	Superior sagittal	Yes	Full
Stocks <i>et al.</i> <sup>2</sup>	Neg	Pos	Change in HA, seizures	R cortical	No	Full
Karci <i>et al.</i> <sup>44</sup>	—	Pos	R-sided weakness, seizures	Superior sagittal	Yes	Full
Yunker <i>et al.</i> <sup>45</sup>	Neg	*	Change in HA, R-sided weakness, seizures	Superior sagittal	No	Full
Said and Casey <sup>46</sup>	Neg	Pos	Change in HA	Cortical vein	Yes	Full
Barrett and Alves <sup>47</sup>	Pos	Pos	Change in HA	Cortical vein	Yes	Full
Borum <i>et al.</i> <sup>32</sup>	—	Pos	Change in HA, migrating symptoms	L transverse	Yes	Full
Todorov <i>et al.</i> <sup>48</sup>	Neg	Pos	Seizure before EBP	Superior sagittal	Yes	Full
Gerwicz <sup>1</sup>	Pos	—	R-sided weakness, seizure	Cortical vein	No	Full
Gerwicz <sup>1</sup>	Pos	—	Change in HA, seizure	Cortical vein	No	Full
Siegle <i>et al.</i> <sup>29</sup>	Pos	—	L-sided weakness	Cortical vein	No	L leg weakness
Hubbert <sup>49</sup>	Pos	—	Change in HA, R-sided weakness	Cortical vein	No	R-sided weakness
Case 1	—	Pos	None	L sigmoid sinus, distal L internal jugular	Yes	Full
Case 2	—	Pos	Dizziness, nausea/vomiting	L transverse sinus	Yes	Full
Case 3	—	Pos	Change in HA: nausea/vomiting, photophobia	L transverse sinus, L internal jugular	Yes	Full
Aidi <i>et al.</i> <sup>30</sup>	—	Pos	Change in HA, diplopia	Superior sagittal	Yes	Full
Aidi <i>et al.</i> <sup>30</sup>	—	Pos	Change in HA, papilledema	Superior sagittal, R lateral	Yes	Full
Wilder-Smith <i>et al.</i> <sup>24</sup>	Pos	—	Change in HA, R-sided weakness, coma	Superior sagittal, straight sinus	Yes	Death
Wilder-Smith <i>et al.</i> <sup>24</sup>	Pos	Pos	Change in HA, tripareisis	Superior sagittal	Yes	Full
Wilder-Smith <i>et al.</i> <sup>24</sup>	Pos	Pos	Change in HA, L-sided weakness, seizures	Superior sagittal, straight sinus	Yes	Full

Shaded area = cases not associated with pregnancy.

\* Positive cerebral angiogram.

CT = computed tomography; EBP = epidural blood patch; HA = headache; ICVT = intracranial venous thrombosis; MRI = magnetic resonance imaging; Neg = negative; Pos = positive.

an EBP, which cannot be performed in the presence of anticoagulation.

When considering the association of ICVT and a positional headache in a parturient after regional anesthesia, two possible relations exist. First, a patient may have both an ICVT and a PDPH. As was previously discussed, either low CSF pressure from a dural puncture predisposes patients to developing ICVT or the two are entirely coincidental. Using the algorithm suggested by Borum *et al.*,<sup>32</sup> if the unintentional dural puncture rate with a Tuohy needle averages 2% and there is an 80% PDPH rate,<sup>33</sup> the incidence of coincidental ICVT and PDPH is approximately 4 persons per year among the 52% of yearly US deliveries who receive epidural anesthesia for delivery.<sup>34</sup> Four of the 16 pregnant and 1 of the nonpregnant cases cited in tables 1 and 2 who had dural punctures with large-bore needles may fall into this category. Approximately 20% of patients will not develop a PDPH after a large-bore dural puncture. A positional headache in this subset of patients may easily be attributed to their dural puncture in the presence of an undiagnosed ICVT.

A second and, based on our review, probably more common scenario is that parturients who are at low risk for PDPH (uncomplicated epidural, small-bore puncture, and multiple attempts) have an ICVT that is attributed to PDPH and are treated as such, most commonly with hydration, caffeine, or EBP. If the symptoms do not completely resolve, but are not progressive, patients may be thought to have experienced a less than complete response to therapy for PDPH and are then expected to resolve over time. After delivery, the hypercoagulable state returns to normal by 2 weeks postpartum,<sup>35</sup> and this may explain why the symptoms in these women improve without specific therapy for ICVT. Patients who have progressive symptoms are more likely to return for follow-up and are eventually diagnosed after neuroimaging. For example, patient 3 from our institution had an antepartum nonpositional occipital headache. After labor, uneventful lumbar epidural, and cesarean delivery, her headache became bifrontal and significantly positional. The patient was treated with caffeine, with initial resolution, though her headache returned within 24 h with associated nausea, vomiting,

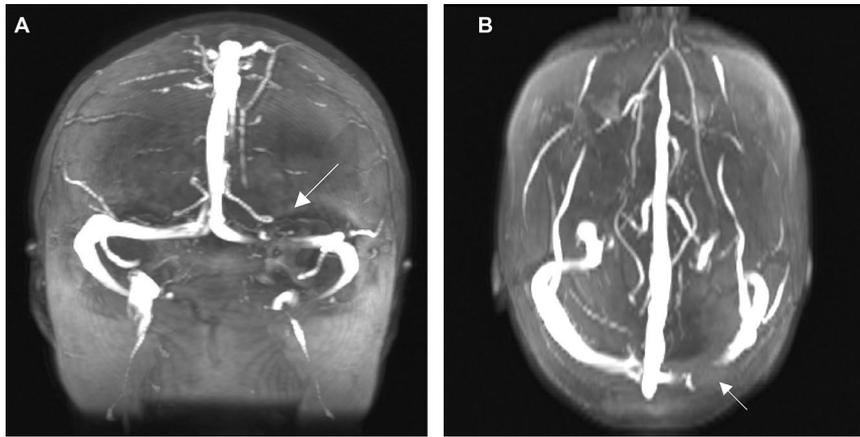

Fig. 1. (A and B) Case 2: Magnetic resonance venography of the head shows lack of flow in the left transverse sinus (arrows) due to thrombosis.

photophobia, and phonophobia. Although this patient's ICVT may have begun in the antepartum period, it was the progression of symptoms that led to further evaluation.

The changing nature of the headache associated with ICVT over time and the fact that it often presents as a positional headache that overlaps the usual timing of and treatment of PDPH in the parturient likely contribute to the confusing clinical picture. In a patient who has had regional anesthesia, a positional headache is often treated as a PDPH. This treatment, as noted in table 1, often occurs before the symptoms that signal a postpartum ICVT become apparent. Of the pregnancy-related cases reviewed in tables 1 and 2, 1 of the 16 patients had no neuraxial procedure or known dural trauma, and another 7 had low risk factors for dural puncture headache (dural puncture with small-bore conical needles, uneventful epidural anesthetic, multiple epidural attempts without obvious dural puncture); however, all presented with positional headache consistent with low intracranial pressure. In 12 of the reviewed patients (11 postpartum and 1 nonpregnant), none of whom had evidence of more serious intracranial pathology, EBP placement occurred in the presence of an undiagnosed ICVT. Four of the 12 received blood patches despite symptoms that suggested that the postural component of their headache was no longer significant. No complications were noted, and all of these 12 patients recovered fully.

All but 1 of the 12 patients (11 postpartum and 1 nonpregnant) reviewed in tables 1 and 2 who received EBP experienced absent, partial, or short-lived (hours) initial relief. Studies of EBP report that 75%<sup>36</sup> to 90%<sup>37</sup> of patients have an excellent initial response, although long-term follow-up of EBP suggest that 60% or fewer patients receive lasting and complete relief.<sup>37</sup> Initial failure of an EBP is certainly not diagnostic but should at least raise suspicion for an undiagnosed ICVT.

Wilder-Smith *et al.*<sup>24</sup> suggest that EBP placement might actually help to protect against ICVT formation in patients who have low CSF pressure headache. It is interesting that none of the patients, pregnant or nonpreg-

nant, who experienced lasting neurologic sequelae had an EBP. Low CSF pressure may allow sagging of intracranial contents, which promotes intracranial vessel damage and venous stasis thought to be necessary for ICVT formation.<sup>24</sup> EBP raises CSF pressure and thus might prevent vessel damage and venous stasis. Turnbull and Shepherd<sup>35</sup> and Zeidan *et al.*<sup>38</sup> suggest that untreated dural puncture headache may lead to an increased risk of subdural hematoma and intracranial hemorrhage through the above mechanisms, and suggest that early rather than later blood patch use might prevent some cases of ICVT, subdural hematoma, and cerebral hemorrhage. This reasoning is speculative, however, and decisions about when to perform an EBP must be weighed against other published clinical data and experience.

Cases 1 and 2 can be used to illustrate diagnostic difficulties when dealing with a postpartum patient with positional headaches after regional anesthesia. The decision to perform a diagnostic MRI, especially before EBP, is challenging given the low incidence of ICVT. Case 1 had an uncomplicated combined spinal-epidural technique for labor analgesia with an 18-gauge Tuohy/27-gauge Whitacre needle. The risk of PDPH with a 27-gauge Whitacre needle is reported to be less than 1%.<sup>39</sup> However, this patient was postpartum and had a previous history of deep venous thrombosis with a pulmonary embolus, both of which increase risk for ICVT. One should at least consider MRI imaging in such a patient before EBP even though the risk of ICVT is smaller than that of PDPH, especially given that her anticoagulation was held to perform an EBP. When her EBP did not provide complete relief, the indication for imaging was even more compelling.

The indication for MRI imaging is not compelling in patient 2 (fig. 1) because she was at lower risk for ICVT than patient 1. She had uneventful lumbar epidural analgesia for labor without recognized dural puncture. The incidence of PDPH after unrecognized dural puncture and uneventful epidural analgesia in parturients is 0.6% or less, and lower than that after dural puncture with a small-gauge Whitacre needle.<sup>40</sup>

In addition, she had no previous history of venous thrombosis, and her headache never lost its postural component. The subsequent increase in headache severity with progressive nausea and vomiting after EBP suggested more serious intracranial pathology, for which she received a diagnostic MRI.

A brief neurologic examination should be performed on all patients before EBP is performed, including those at high risk for PDPH. This examination should include ocular and facial movements and gross motor and sensory examinations and be targeted at eliciting symptoms of more severe intracranial pathology. The more extensive exam suggested by Martin and Hauser<sup>41</sup> (evaluation of: pupils, ocular movements, optic fundus, facial movements, speech, arm and leg strength, reflexes, and sensation to pinprick and vibration bilaterally in hands and feet) should be considered on patients who fail EBP and in those who are at low risk for PDPH (*i.e.*, patients with dural puncture with small-bore needles, or epidural placement without obvious dural puncture). The majority of patients in our review experienced a change in the headache pattern over time representing a progression of intracranial pathology (table 1). The average time that the change in headache was noted was approximately 4 days, with a range of 1.5–10 days. Neuroimaging should be performed if abnormality on examination is noted or if the patient's symptoms change over time.<sup>19</sup>

### Summary and Specific Recommendations

The complete differential diagnosis of the postpartum headache is extensive and beyond the scope of this review. ICVT must be considered in differential diagnosis of the parturient with a headache after regional anesthesia. After reviewing the literature and the published case reports, several themes emerge. ICVT in this population often presents with or is associated with a positional headache which is often attributed to PDPH. The character of the headache associated with ICVT most often changes over time. EBP often does not provide initial relief, although it seems to have little sequelae if performed in patients who have a subsequent diagnosis of ICVT. Published reviews of this disorder consist of small numbers, the mechanism of ICVT formation remains unclear, and the true incidence in this population remains ill defined because there are likely cases that are never diagnosed. Heightened awareness of ICVT may lead to earlier diagnosis, more information about the clinical course, and better identification of patients at higher risk. Although most pregnant patients do well, severe neurologic morbidity can occur if ICVT is unrecognized.

Based on our review, we offer the following specific recommendations:

- ICVT should be included in the differential diagnosis of all postpartum headaches, particularly after a regional

anesthetic in which there is no recognized dural puncture or one with a small-bore needle.

- A brief neurologic examination should be performed on all patients before EBP is performed, including those at high risk for dural puncture headache.
- Focal deficits and mental status changes point toward more detailed neurologic examination and imaging before consideration of an EBP.

Consider imaging if:

- character of the headache changes
- EBP does not provide initial improvement or relief of short duration
- there are additional risk factors for ICVT
- examination results are suggestive of more severe intracranial pathology

### References

1. Gewirtz EC: Cortical vein thrombosis may mimic postdural puncture headache. *Reg Anesth* 1986; 12:188-90
2. Stocks GM, Wooller DJ, Young JM, Fernando R: Postpartum headache after epidural blood patch: Investigation and diagnosis. *Br J Anaesth* 2000; 84:407-10
3. Benzon HT, Iqbal M, Tallman MS, Boehlke L, Russell EJ: Superior sagittal sinus thrombosis in a patient with postdural puncture headache. *Reg Anesth Pain Med* 2003; 28:64-7
4. Kendall D: Thrombosis of intracranial veins. *Brain* 1948; 71:391-8
5. Lorincz AB, Moore RY: Puerperal cerebral venous thrombosis. *Am J Obstet Gynecol* 1962; 83:311-9
6. Lanska DJ, Kryscio RJ: Risk factors for peripartum and postpartum stroke and intracranial venous thrombosis. *Stroke* 2000; 31:1274-82
7. Bansal BC, Gupta RR, Prakash C: Stroke during pregnancy and puerperium in young females below the age of 40 years as a result of cerebral venous/venous sinus thrombosis. *Jpn Heart J* 1980; 21:171-83
8. Srinivasan K: Cerebral venous and arterial thrombosis in pregnancy and puerperium: A study of 135 patients. *Angiology* 1983; 34:731-46
9. Mas JL, Lamy C: Stroke in pregnancy and the puerperium. *J Neurol* 1998; 245:305-13
10. Bousser MG: Cerebral venous thrombosis: Diagnosis and management. *J Neurol* 2000; 247:252-8
11. Ameri A, Bousser MG: Cerebral venous thrombosis. *Neurol Clin* 1992; 10:87-111
12. Ferro JM, Lopes MG, Rosas MJ, Ferro MA, Fontes J: Long-term prognosis of cerebral vein and dural sinus thrombosis: Results of the VENOPORT study. *Cerebrovasc Dis* 2002; 13:272-8
13. Cantu C, Barinagarrementeria F: Cerebral venous thrombosis associated with pregnancy and puerperium: Review of 67 cases. *Stroke* 1993; 24:1880-4
14. Masuhr F, Mehraein S, Einhaupl K: Cerebral venous and sinus thrombosis. *J Neurol* 2004; 251:11-23
15. Phillips MF, Bagley LJ, Sinson GP, Raps EC, Galetta SL, Zager EL, Hurst RW: Endovascular thrombolysis for symptomatic cerebral venous thrombosis. *J Neurosurg* 1999; 90:65-71
16. Weatherby SJ, Edwards NC, West R, Heafield MT: Good outcome in early pregnancy following direct thrombolysis for cerebral venous sinus thrombosis. *J Neurol* 2003; 250:1372-3
17. de Bruijn SF, Stam J: Randomized, placebo-controlled trial of anticoagulant treatment with low-molecular-weight heparin for cerebral sinus thrombosis. *Stroke* 1999; 30:484-8
18. Einhaupl KM, Villringer A, Meister W, Mehraein S, Garner C, Pellkofer M, Haberl RL, Pfister HW, Schmiedek P: Heparin treatment in sinus venous thrombosis. *Lancet* 1991; 338:597-600
19. Canhao P, Ferro JM, Lindgren AG, Bousser MG, Stam J, Barinagarrementeria F: Causes and predictors of death in cerebral venous thrombosis. *Stroke* 2005; 36:1720-5
20. Ferro JM, Lopes MG, Rosas MJ, Fontes J: Delay in hospital admission of patients with cerebral vein and dural sinus thrombosis. *Cerebrovasc Dis* 2005; 19:152-6
21. Imai WK, Everhart FR Jr, Sanders JM Jr: Cerebral venous sinus thrombosis: Report of a case and review of the literature. *Pediatrics* 1982; 70:965-70
22. Halpern JP, Morris JG, Driscoll GL: Anticoagulants and cerebral venous thrombosis. *Aust N Z J Med* 1984; 14:643-8
23. Lamy C, Sharshar T, Mas JL: Cerebrovascular diseases in puerperium [in French]. *Rev Neurol (Paris)* 1996; 152:422-40

24. Wilder-Smith E, Kothbauer-Margreiter I, Lammle B, Sturzenegger M, Ozdoba C, Hauser SP: Dural puncture and activated protein C resistance: Risk factors for cerebral venous sinus thrombosis. *J Neurol Neurosurg Psychiatry* 1997; 63:351-6
25. Bonnar J, McNichol G, Douglas A: Coagulation and fibrinolytic mechanisms during and after normal childbirth. *BMJ* 1970; 2:200-3
26. Mehraein S, Ortwein H, Busch M, Weih M, Einhaupl K, Masuhr F: Risk of recurrence of cerebral venous and sinus thrombosis during subsequent pregnancy and puerperium. *J Neurol Neurosurg Psychiatry* 2003; 74:814-6
27. Lamy C, Hamon JB, Coste J, Mas JL: Ischemic stroke in young women: Risk of recurrence during subsequent pregnancies. French Study Group on Stroke in Pregnancy. *Neurology* 2000; 55:269-74
28. Preter M, Tzourio C, Ameri A, Bousser MG: Long-term prognosis in cerebral venous thrombosis: Follow-up of 77 patients. *Stroke* 1996; 27:243-6
29. Siegle JH, Dewan DM, James FM III: Cerebral infarction following spinal anesthesia for cesarean section. *Anesth Analg* 1982; 61:390-2
30. Aidi S, Chaunu MP, Biousse V, Bousser MG: Changing pattern of headache pointing to cerebral venous thrombosis after lumbar puncture and intravenous high-dose corticosteroids. *Headache* 1999; 39:559-64
31. Pannullo SC, Reich JB, Krol G, Deck MD, Posner JB: MRI changes in intracranial hypotension. *Neurology* 1993; 43:919-26
32. Borum SE, Naul LG, McLeskey CH: Postpartum dural venous sinus thrombosis after postdural puncture headache and epidural blood patch. *ANESTHESIOLOGY* 1997; 86:487-90
33. Turnbull DK, Shepherd DB: Post-dural puncture headache: pathogenesis, prevention and treatment. *Br J Anaesth* 2003; 91:718-29
34. Bucklin BA, Hawkins JL, Anderson JR, Ullrich FA: Obstetric anesthesia workforce survey: Twenty-year update. *ANESTHESIOLOGY* 2005; 103:645-53
35. Ygge J: Changes in blood coagulation and fibrinolysis during the puerperium. *Am J Obstet Gynecol* 1969; 104:2-12
36. Safa-Tisseront V, Thormann F, Malassine P, Henry M, Riou B, Coriat P, Seebacher J: Effectiveness of epidural blood patch in the management of postdural puncture headache. *ANESTHESIOLOGY* 2001; 95:334-9
37. Taivainen T, Pitkanen M, Tuominen M, Rosenberg PH: Efficacy of epidural blood patch for postdural puncture headache. *Acta Anaesthesiol Scand* 1993; 37:702-5
38. Zeidan A, Farhat O, Maaliki H, Baraka A: Does postdural puncture headache left untreated lead to subdural hematoma? Case report and review of the literature. *Int J Obstet Anesth* 2006; 15:50-8
39. Lambert DH, Hurley RJ, Hertwig L, Datta S: Role of needle gauge and tip configuration in the production of lumbar puncture headache. *Reg Anesth* 1997; 22:66-72
40. Okell RW, Sprigge JS: Unintentional dural puncture: A survey of recognition and management. *Anaesthesia* 1987; 42:1110-3
41. Martin J, Hauser S: Approach to the patient with neurological disease, Principles of Internal Medicine, 15th edition. Edited by Braunwald E, Fauci A, Kasper D, Hauser S, Longo D, Jameson J. New York, McGraw-Hill, 2001, pp 2328-31
42. Chisholm ME, Campbell DC: Postpartum postural headache due to superior sagittal sinus thrombosis mistaken for spontaneous intracranial hypotension. *Can J Anaesth* 2001; 48:302-4
43. Ravindran RS, Zandstra GC, Viegas OJ: Postpartum headache following regional analgesia: A symptom of cerebral venous thrombosis. *Can J Anaesth* 1989; 36:705-7
44. Karci A, Boyaci F, Yaka E, Cakmur R, Men S, Elar Z: Cerebral venous thrombosis initially considered as a complication of spinal-epidural anaesthesia. *J Int Med Res* 2005; 33:711-4
45. Younker D, Jones MM, Adenwala J, Citrin A, Joyce TH III: Maternal cortical vein thrombosis and the obstetric anesthesiologist. *Anesth Analg* 1986; 65:1007-12
46. Said S, Casey C: Idiopathic cerebral cortical venous thrombosis in pregnancy. *J Obstet Gynaecol* 2003; 23:561-1
47. Barrett J, Alves E: Postpartum cerebral venous sinus thrombosis after dural puncture and epidural blood patch. *J Emerg Med* 2005; 28:341-2
48. Todorov L, Laurito CE, Schwartz DE: Postural headache in the presence of cerebral venous sinus thrombosis. *Anesth Analg* 2005; 101:1499-500
49. Hubbert CH: Dural puncture headache suspected, cortical vein thrombosis diagnosed (letter). *Anesth Analg* 1987; 66:285